

Skeletal System



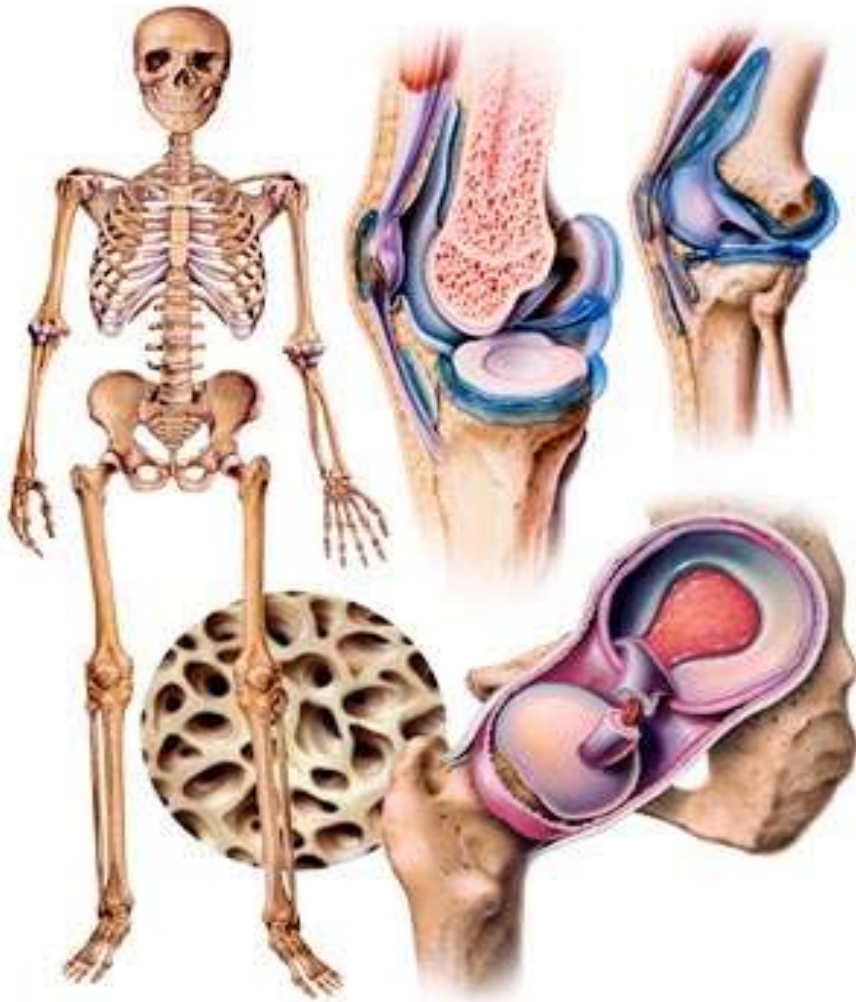

Dr.K.B.Srinivasan,M.P.T (Sports),
**TAMILNADU PHYSICAL EDUCATION
AND SPORTS UNIVERSITY.**

Function of the Skeletal System

- Support- framework that supports body and cradles its soft organs
- Protection- for delicate organs, heart, lungs, brain
- Movement- bones act as levers for muscles
- Mineral storage- calcium & phosphate
- Blood cell formation- hematopoiesis

Types of Bones

- Long Bones- metacarples, metatarsals, phalanges, humerus, ulna, radius, tibia, fibula
- Short Bones- carpals, tarsals
- Flat Bones- rib, scapula, skull, sternum
- Irregular Bones- vertebrae, some facial bones
- Sesamoid- patella

Bone Classification



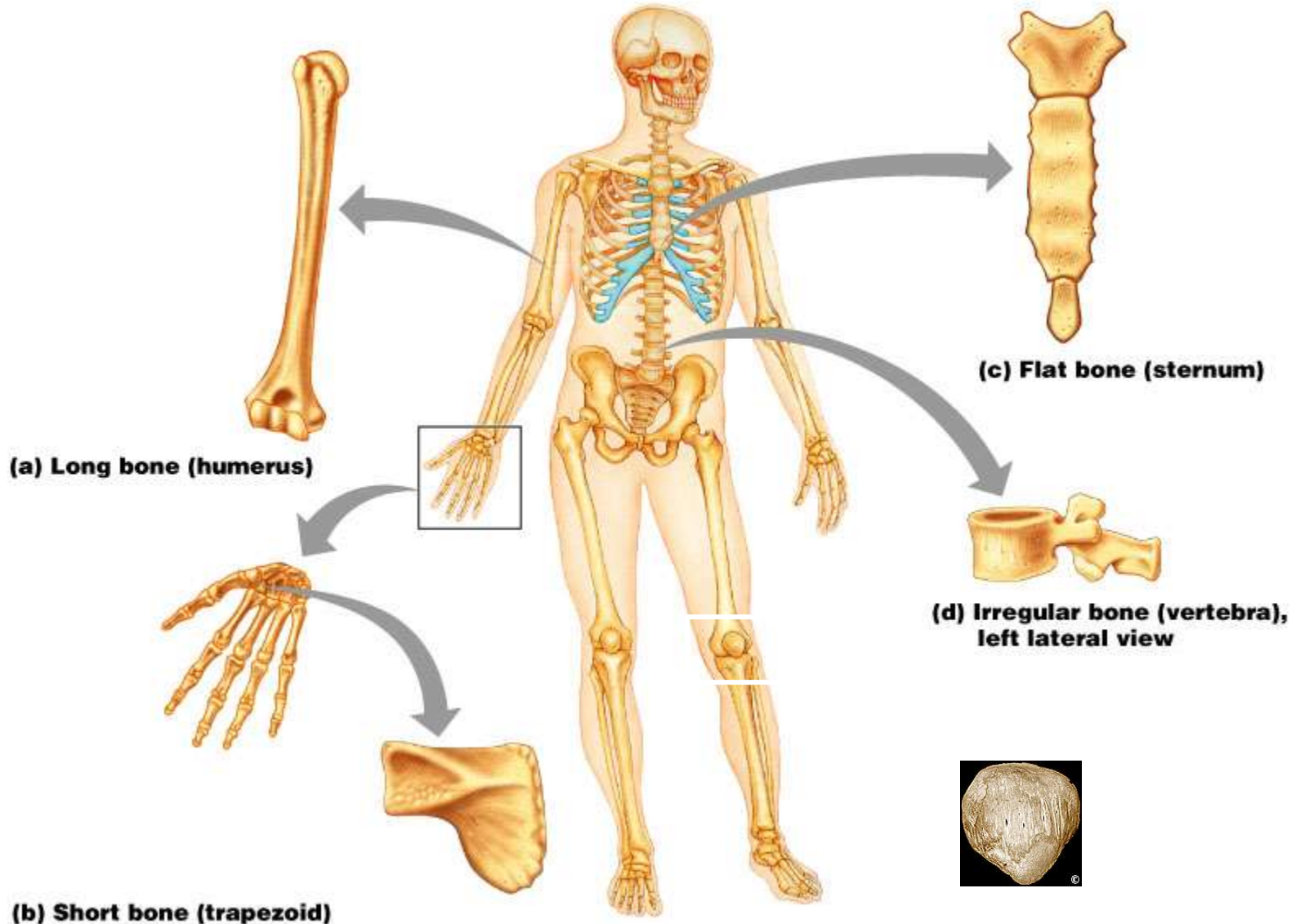

Anatomy of a Long Bone



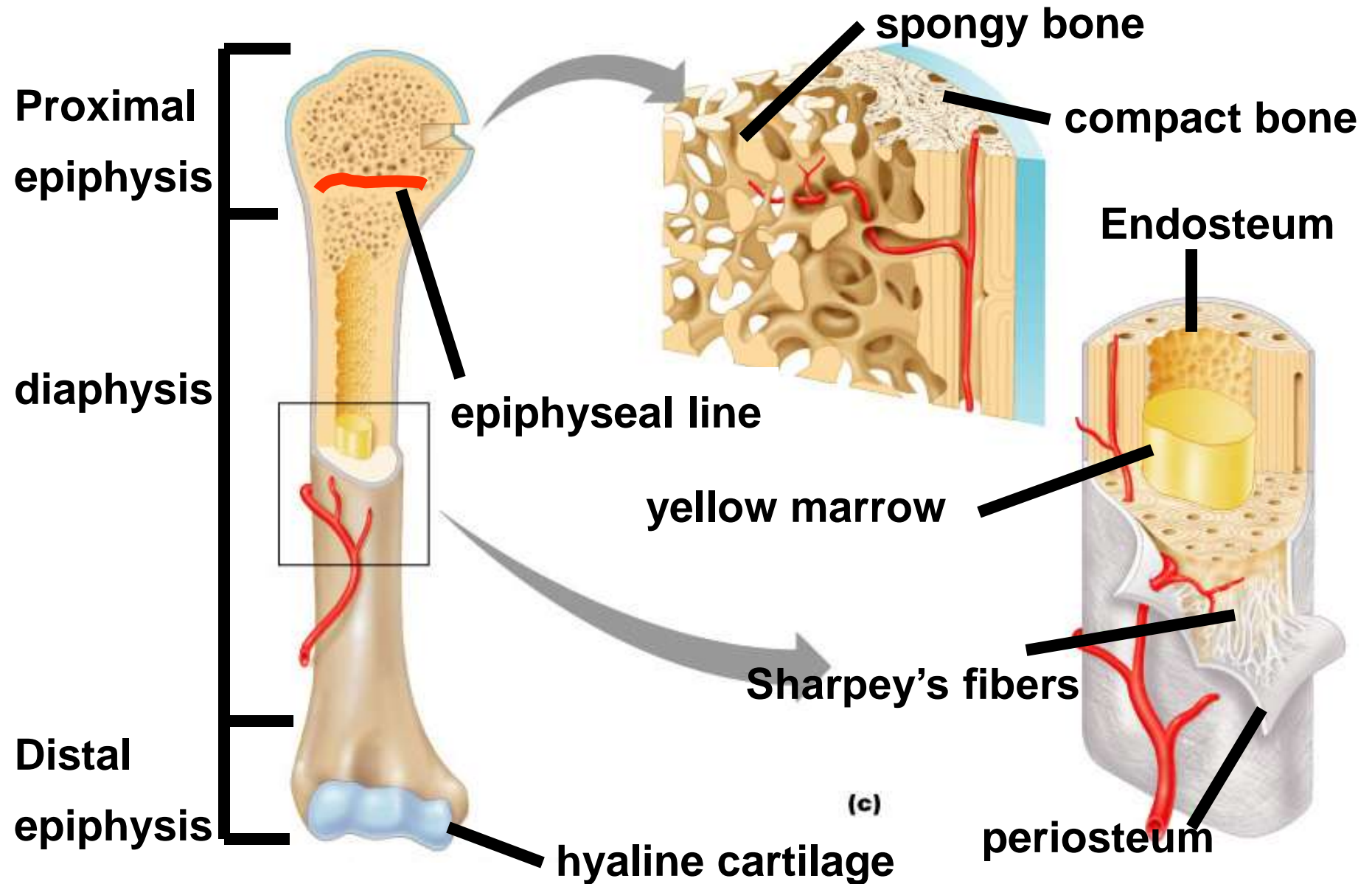

Axial Skeleton



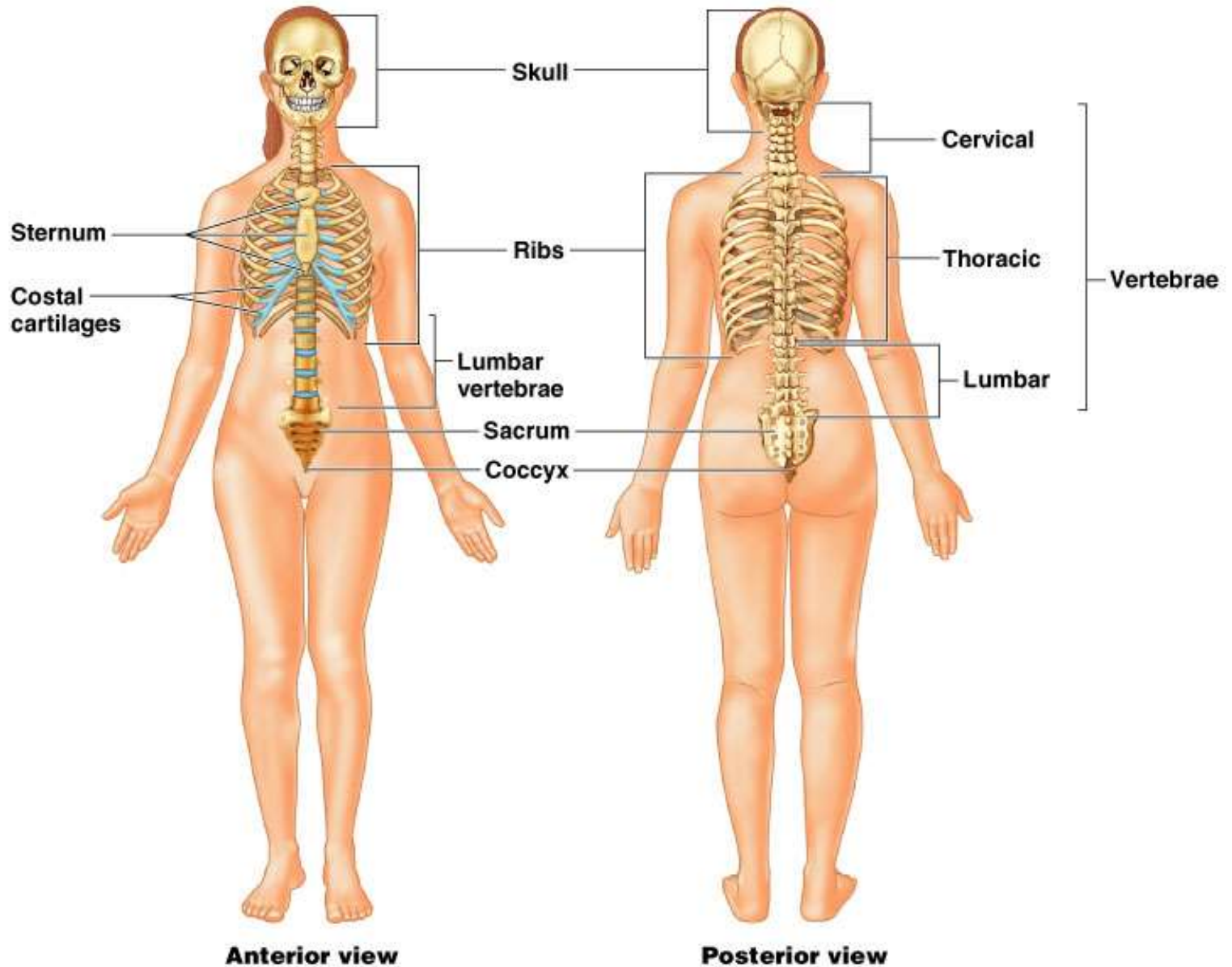

Appendicular Skeleton



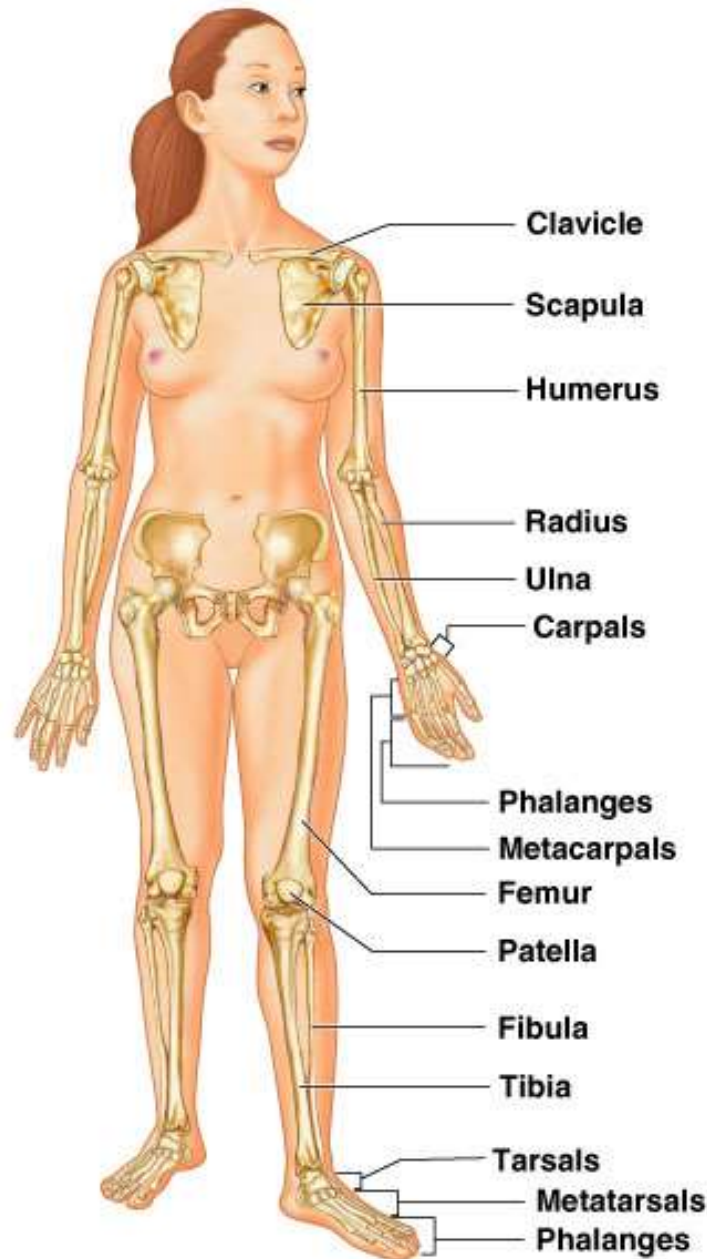

Axial Skeleton



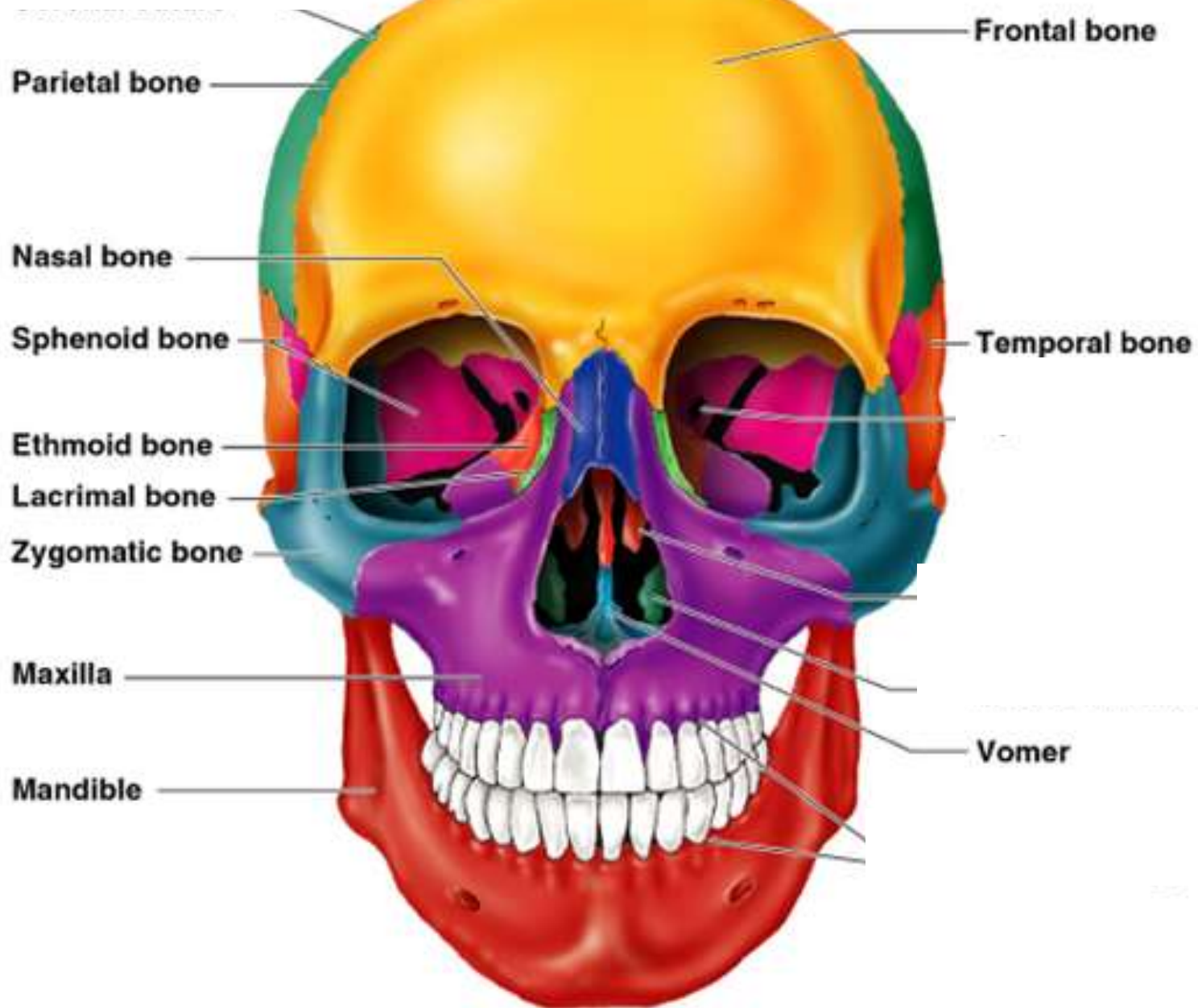

Axial Skeleton

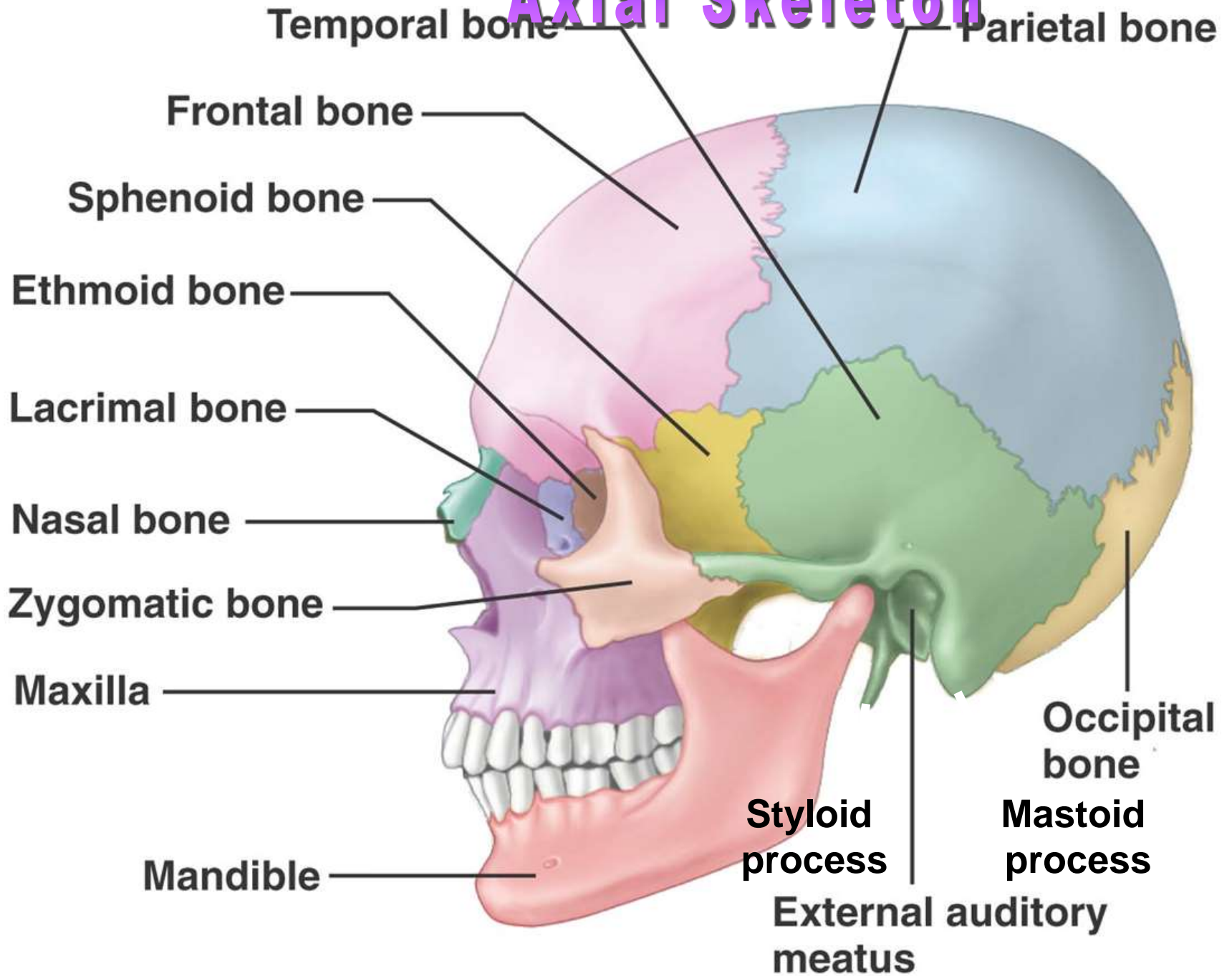

Axial Skeleton

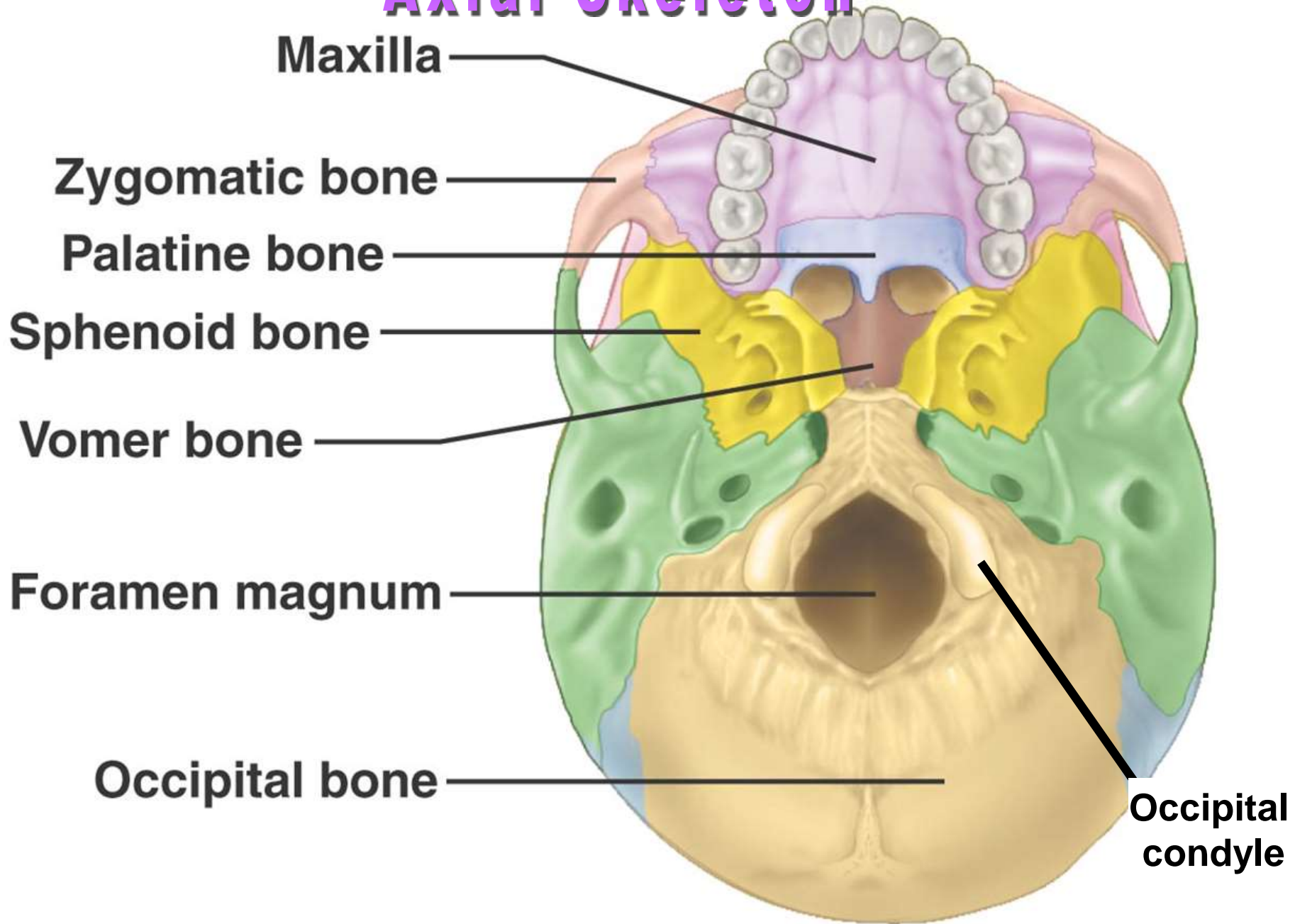

Axial Skeleton

Posterior View



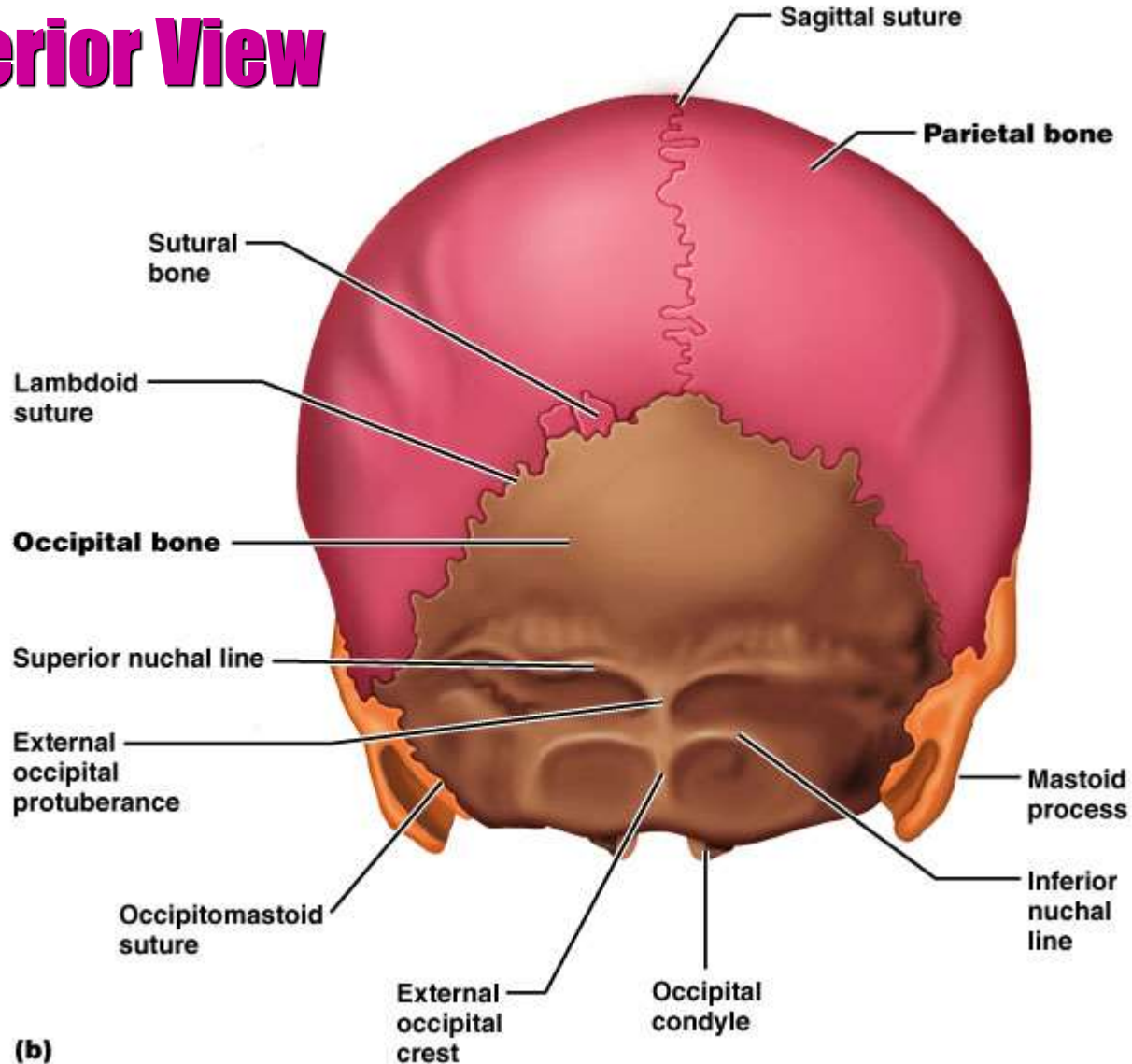

Sinal Cavities



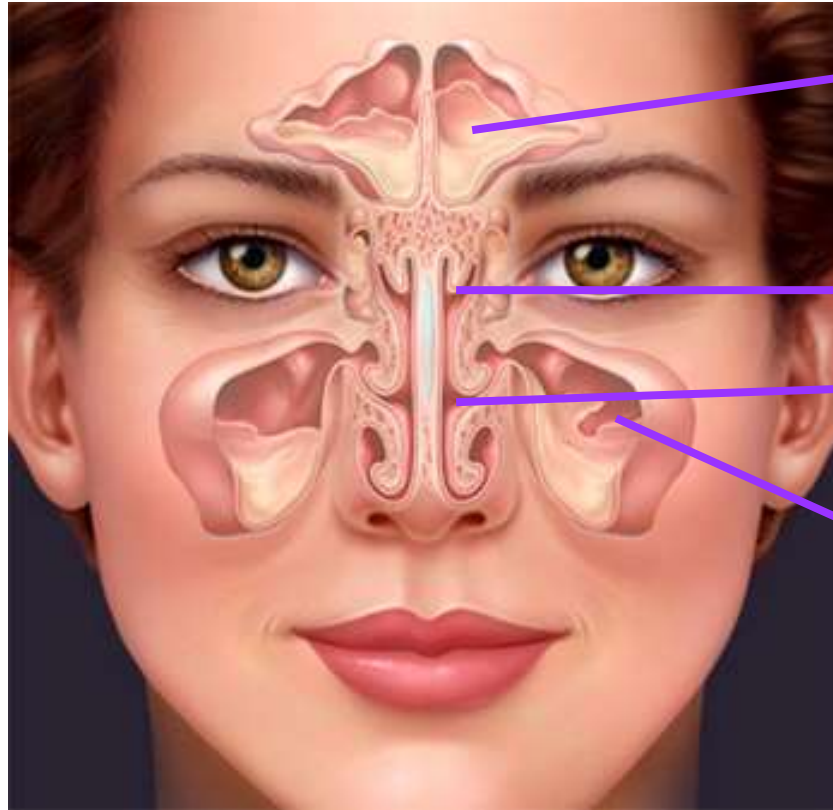

Frontal Sinus

Ethmoid Sinus

Sphenoid Sinus

Maxillary Sinus

Axial Skeleton

The Vertebral Column

Cervical Vertebrae

(7)

Thoracic Vertebrae

(12)

Lumbar Vertebrae (5)

Sacrum

Coccyx



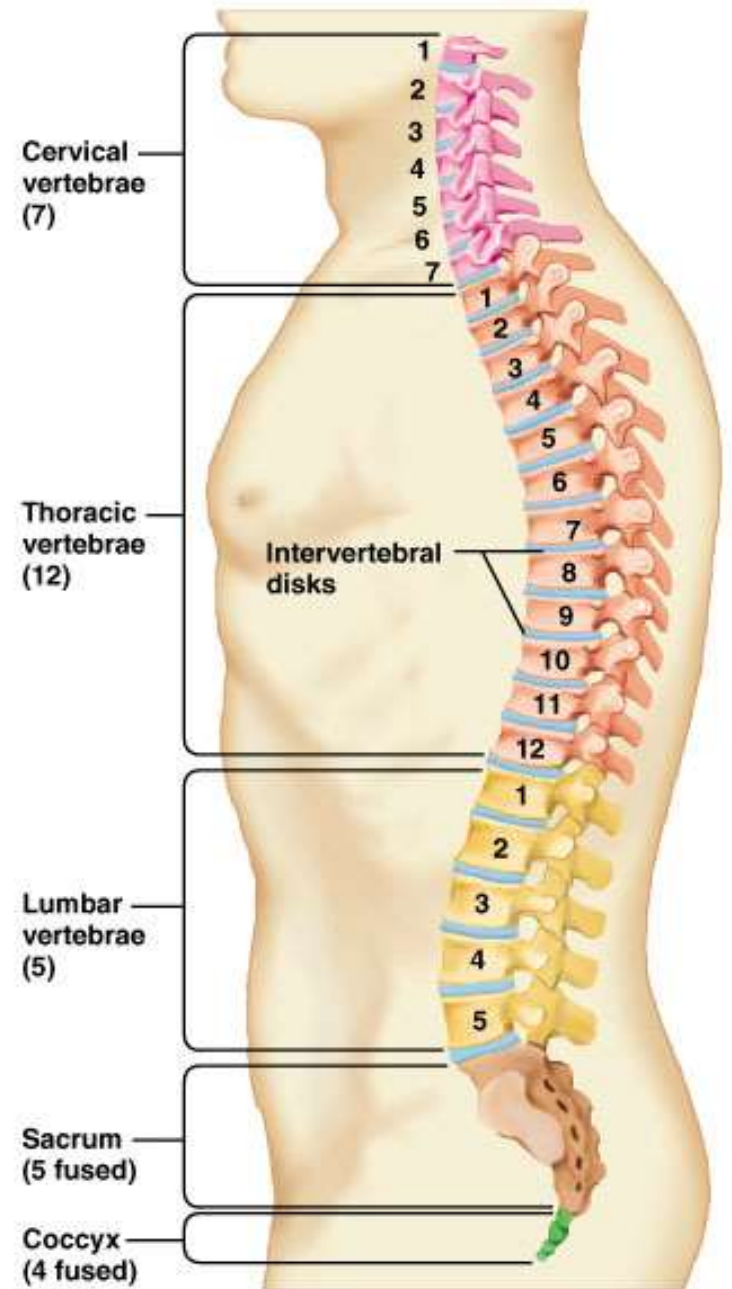

Cervical Vertebrae



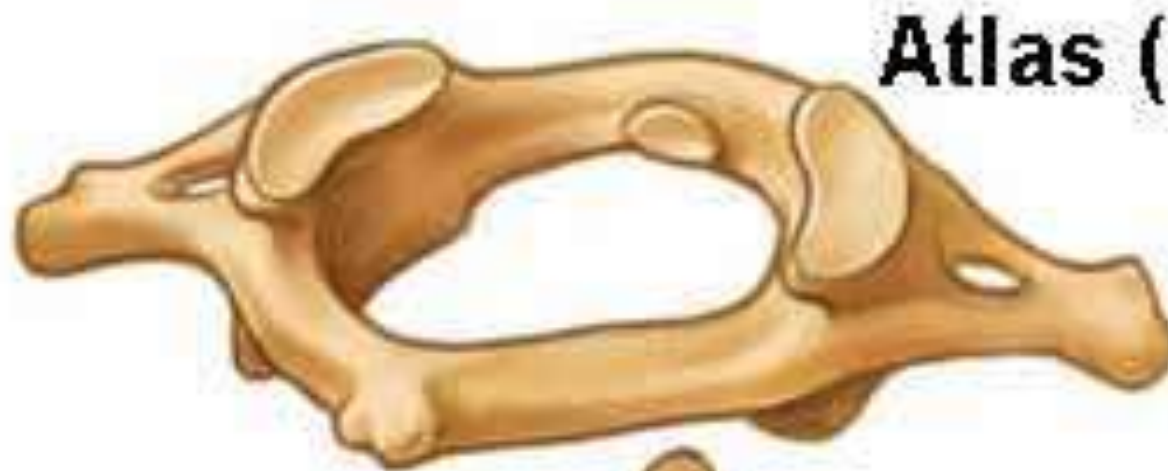

Atlas (C1)



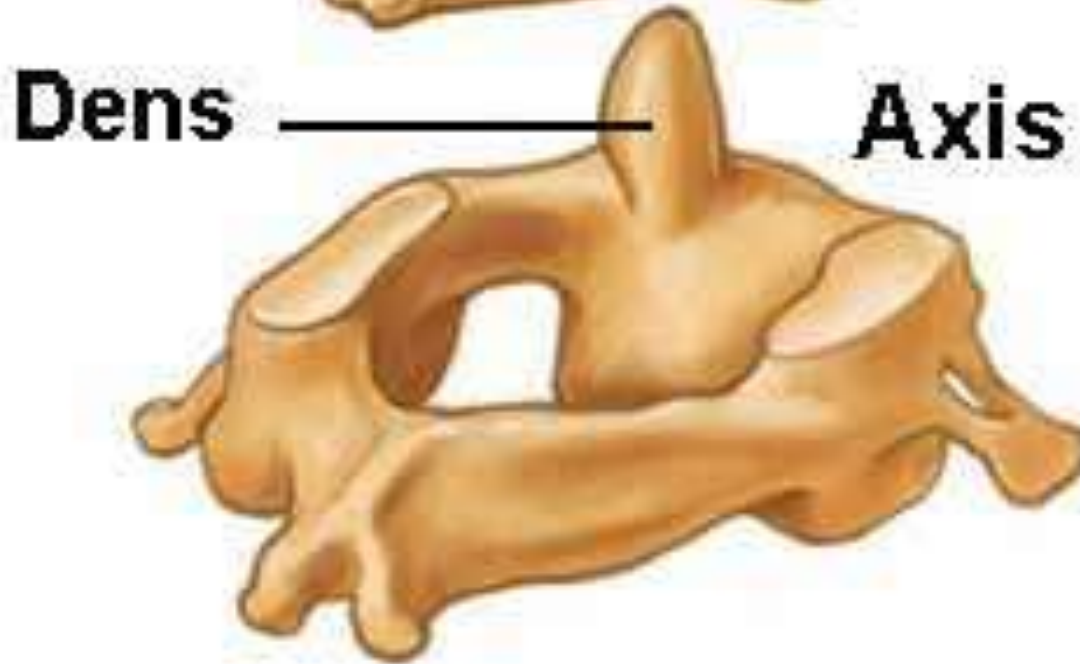

Dens

Axis (C2)



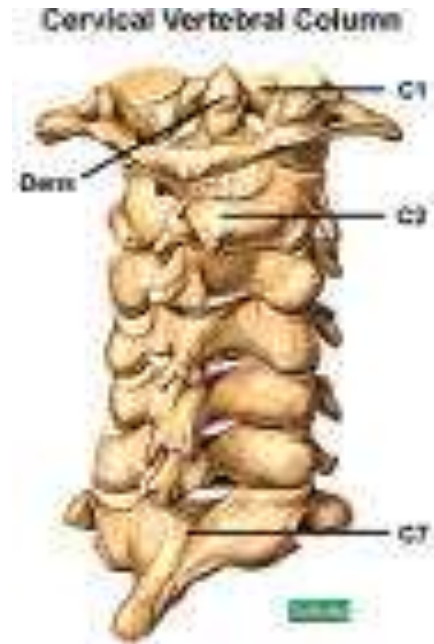

Thoracic Vertebrae

Axial (Overhead) View

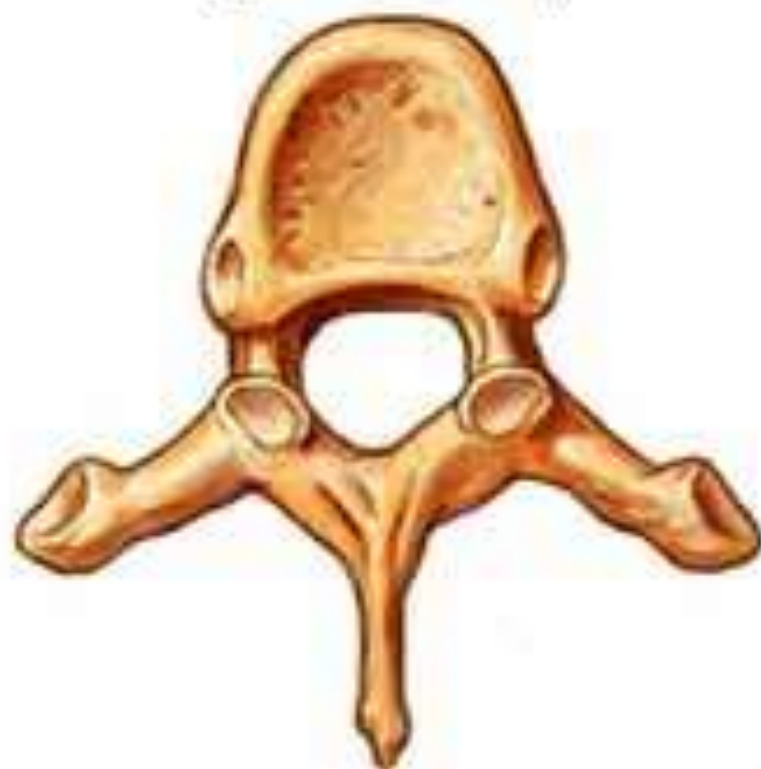

Lateral (Side) View



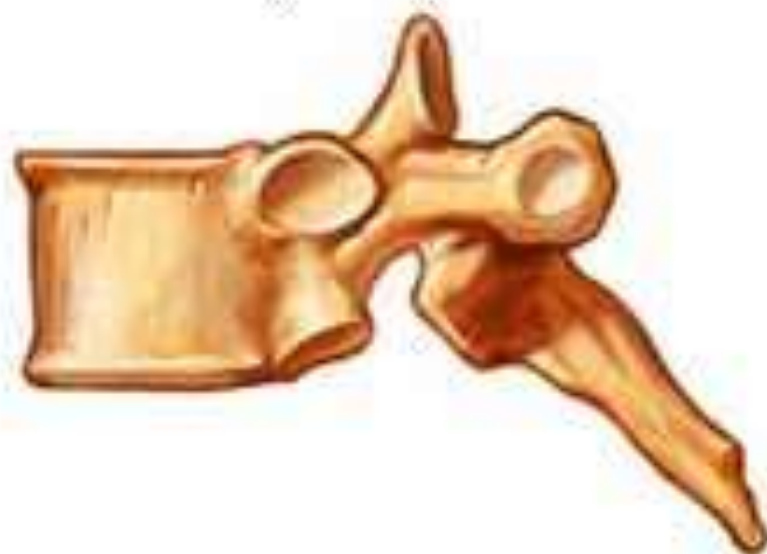

Lumbar Vertebrae

**Axial
(Overhead)
View**



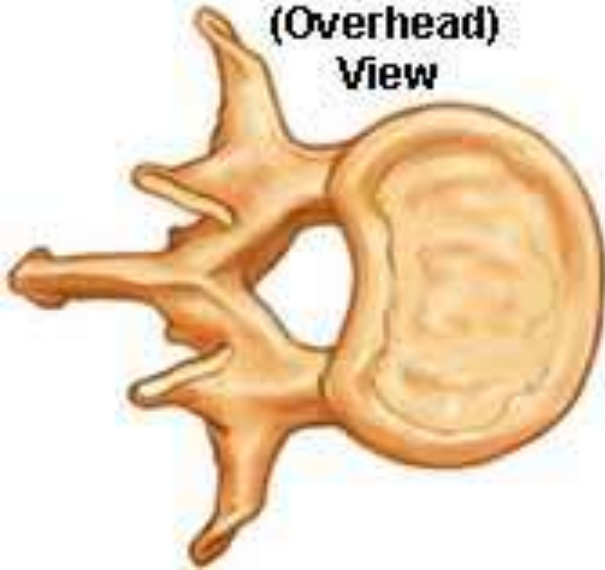

**Lateral
(Side)
View**

**Annulus
fibrosus** **Nucleus
pulposus**



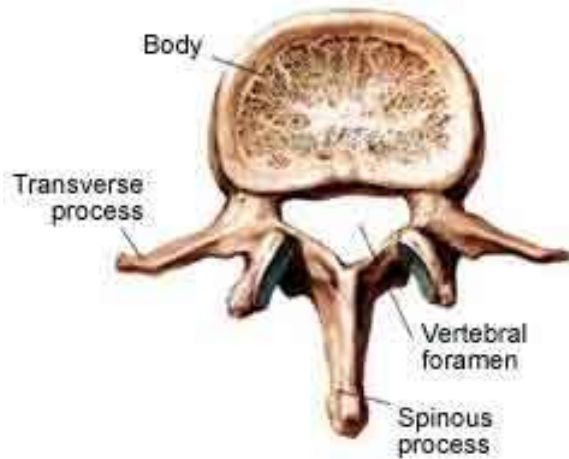

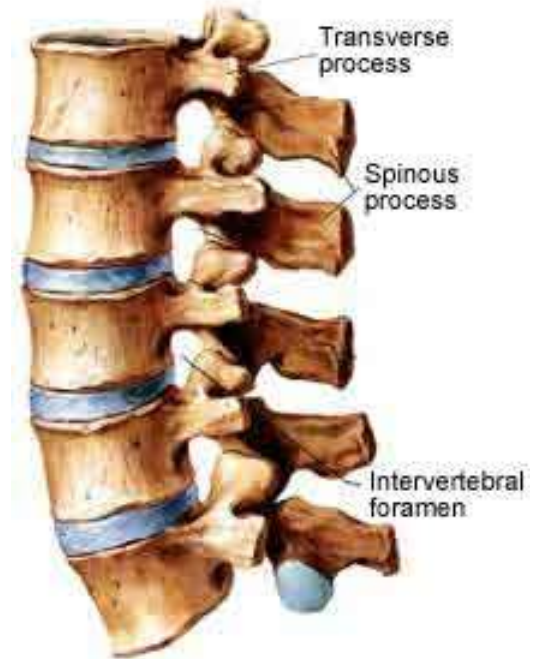

Axial Skeleton

The Thoracic Cage



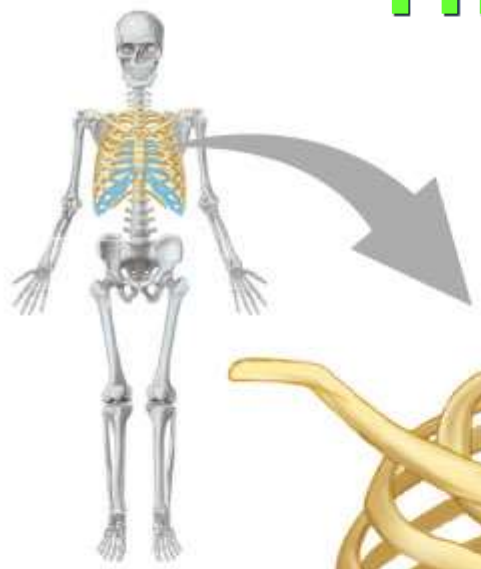

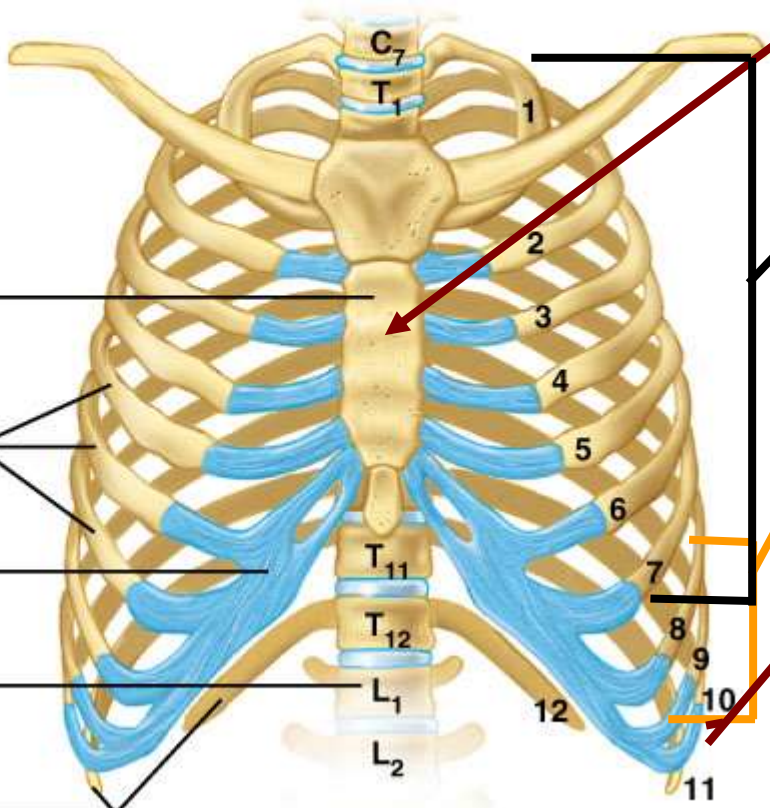

Sternum

True Ribs (7)

False Ribs (3)

Floating Ribs (2)

Sternum
(breast bone)

Ribs

Cartilage

Vertebral column

Floating ribs

Axial Skeleton

Sacrum & Coccyx

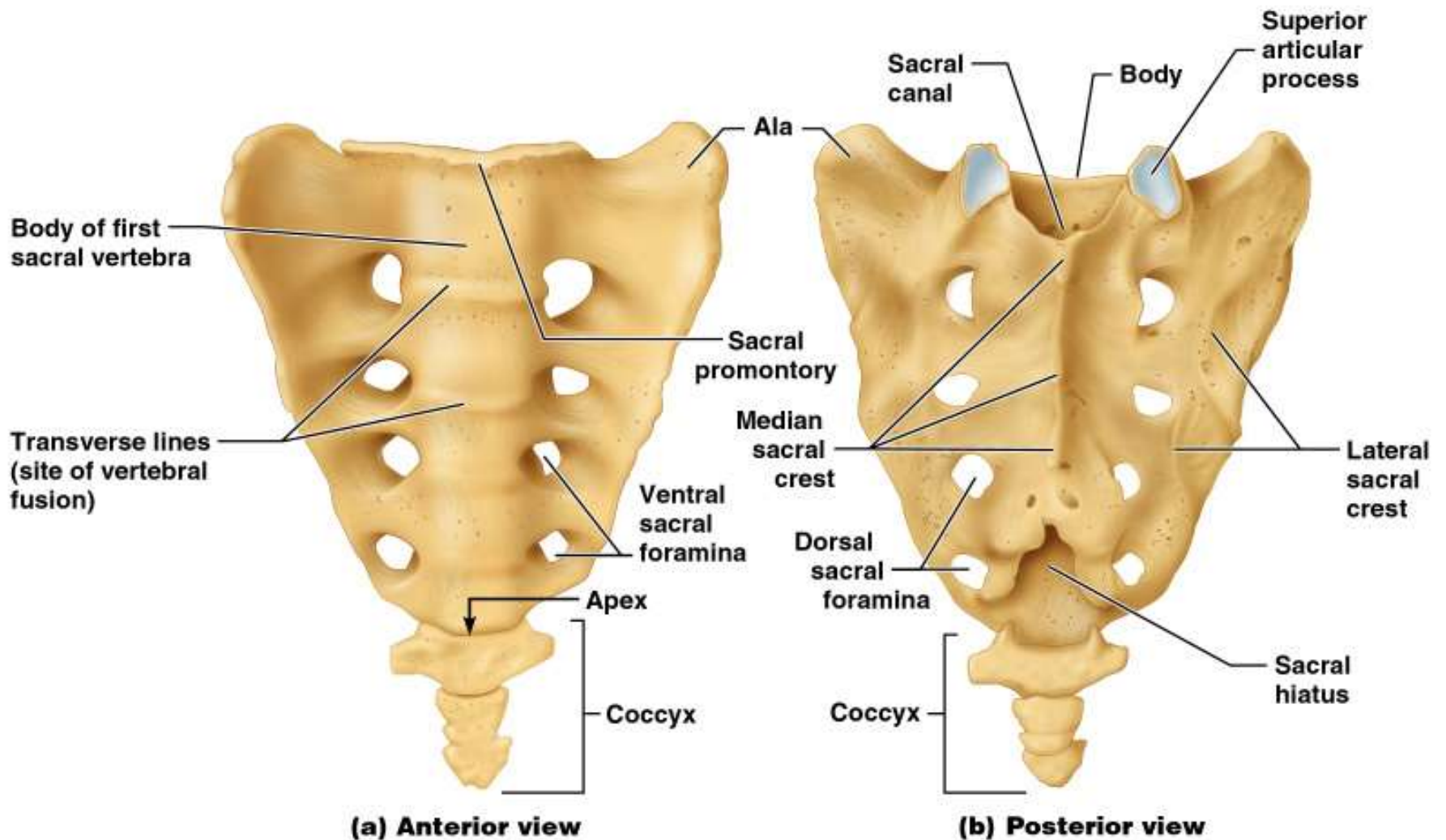

Appendicular Skeleton

Bones of the Pectoral Girdle



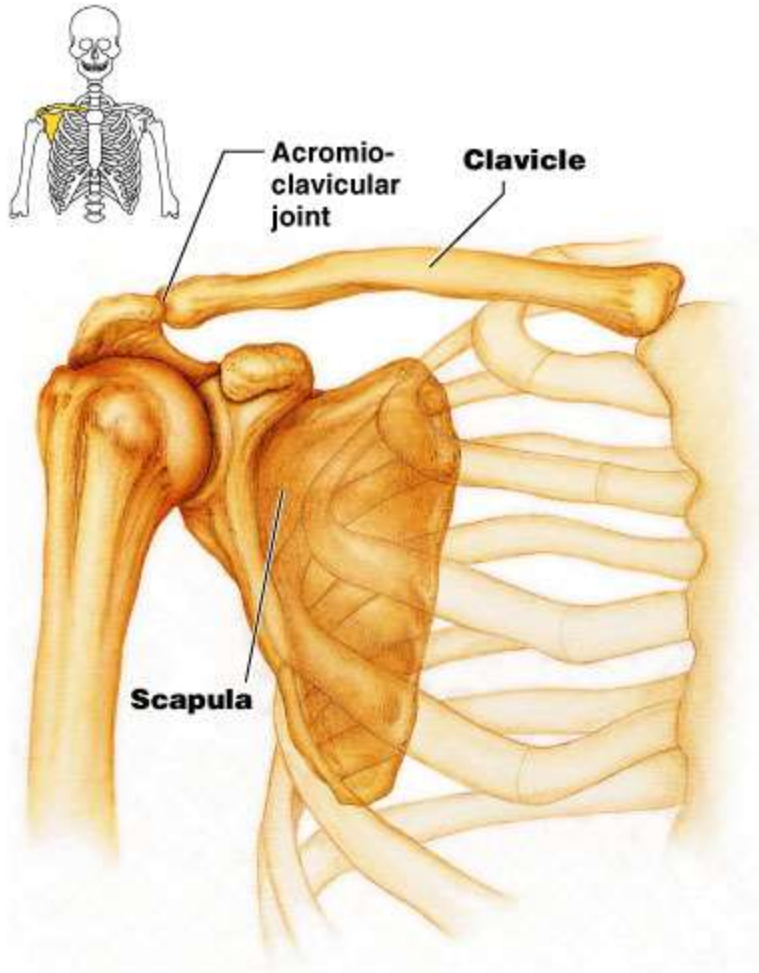

(a) Articulated pectoral girdle

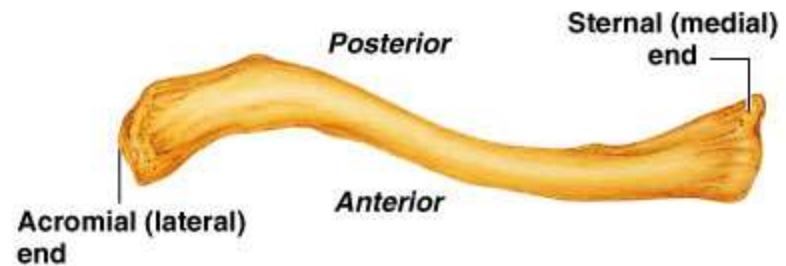

(b) Right clavicle, superior view

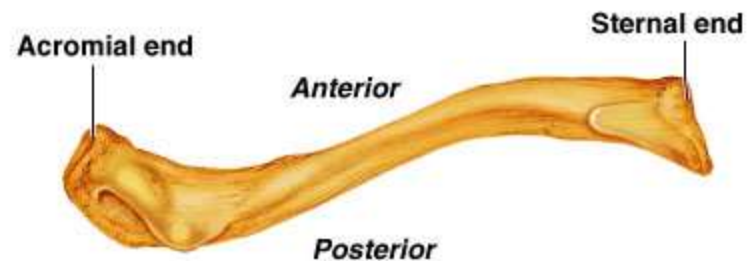

(c) Right clavicle, inferior view

Appendicular Skeleton



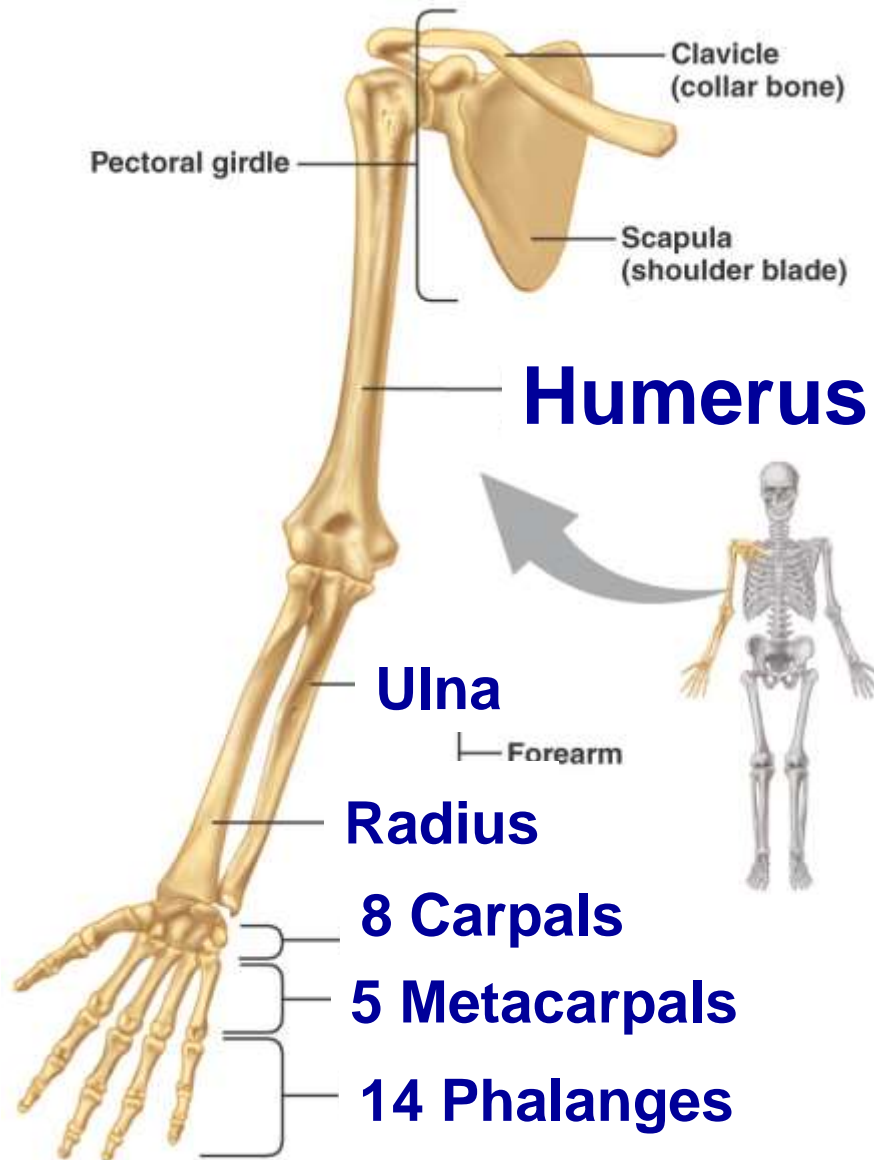

Humerus



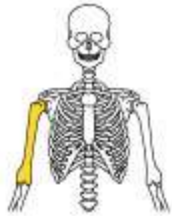

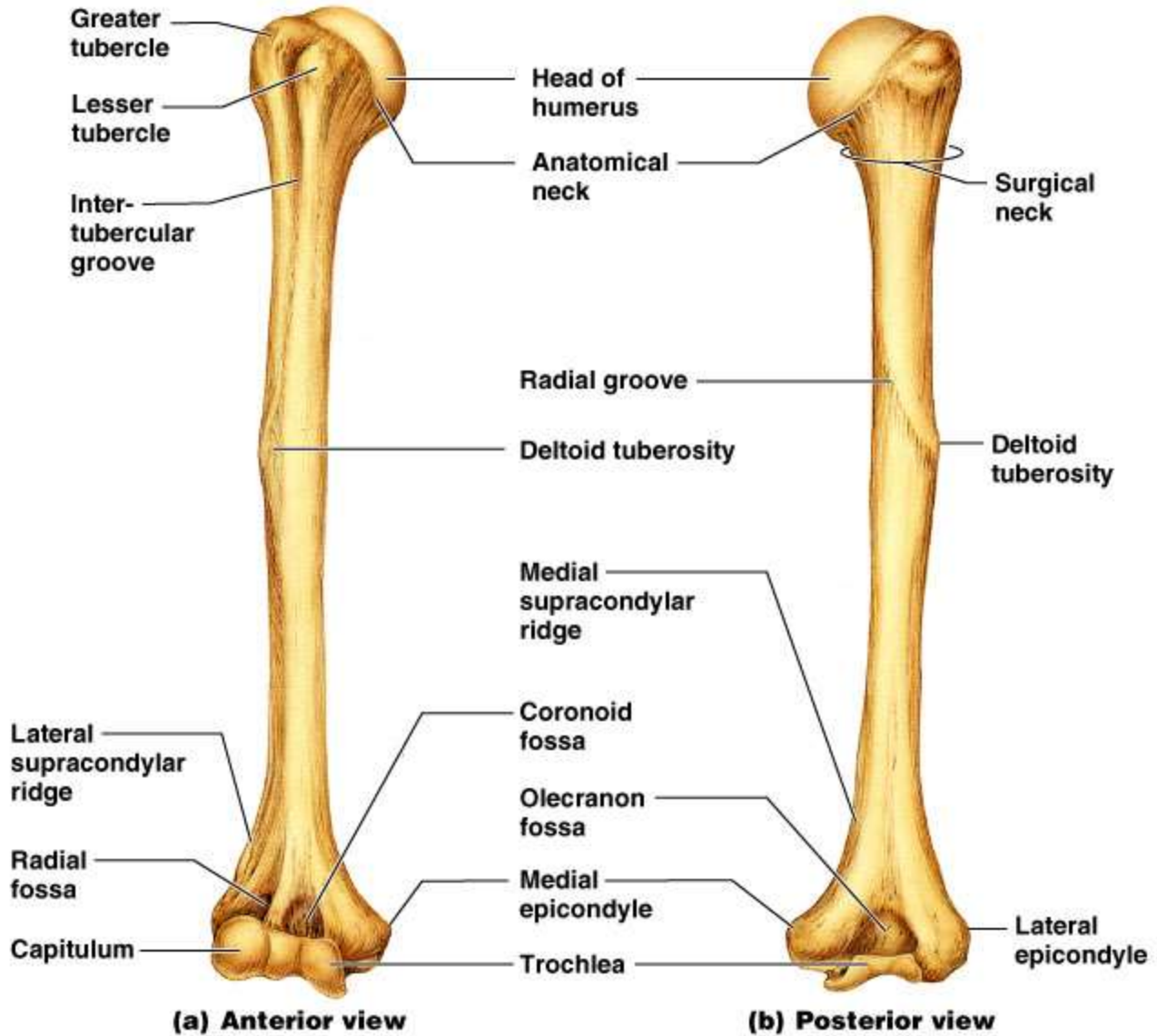

Ulna & Radius



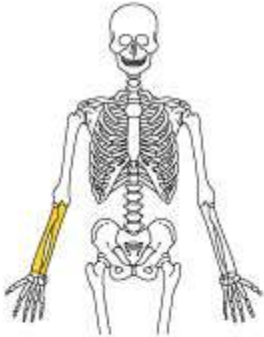

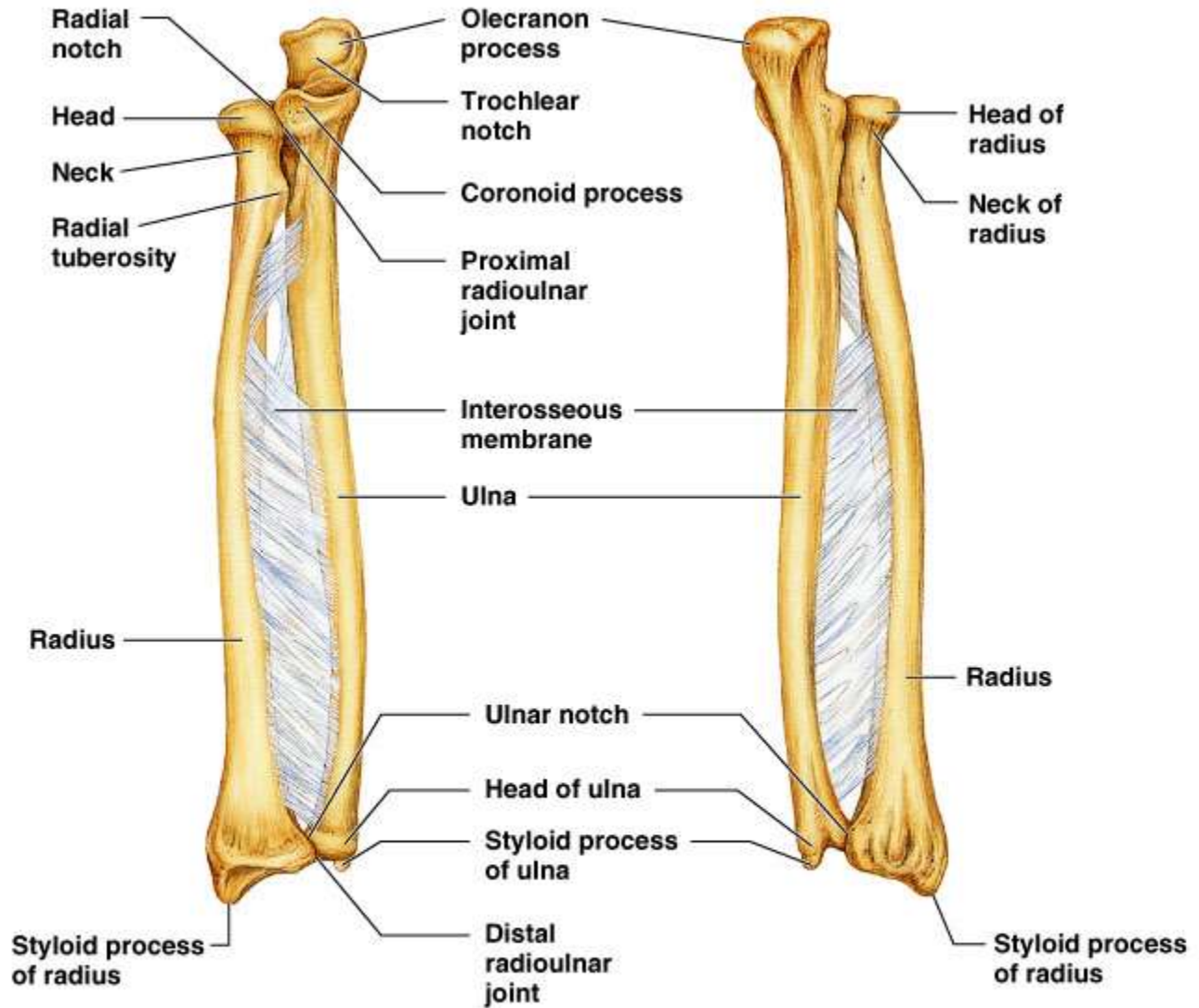

(a) Anterior view

(b) Posterior view

Hand Bones

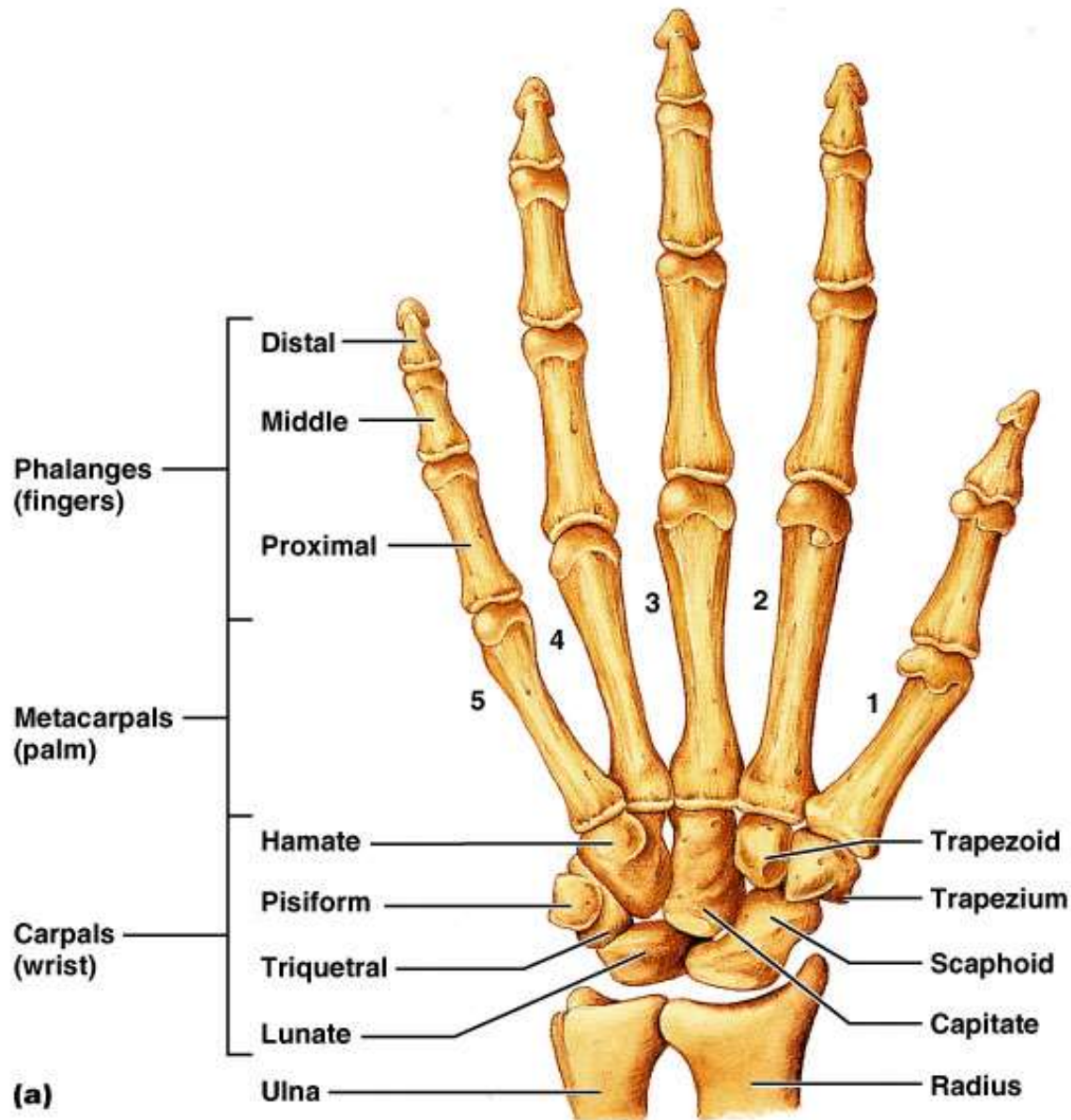

Appendicular Skeleton

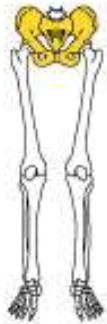

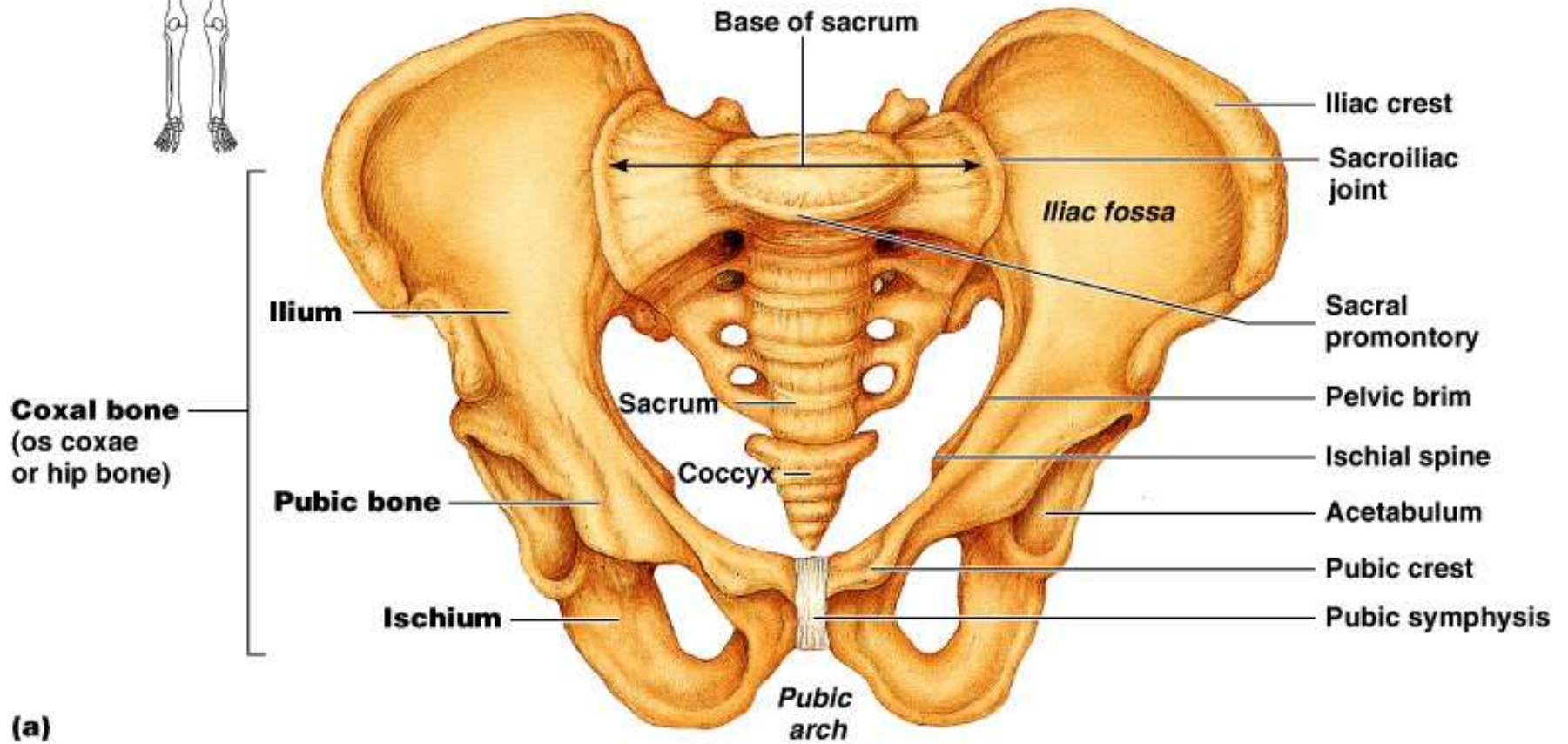

Appendicular Skeleton

Pelvis (lateral view)



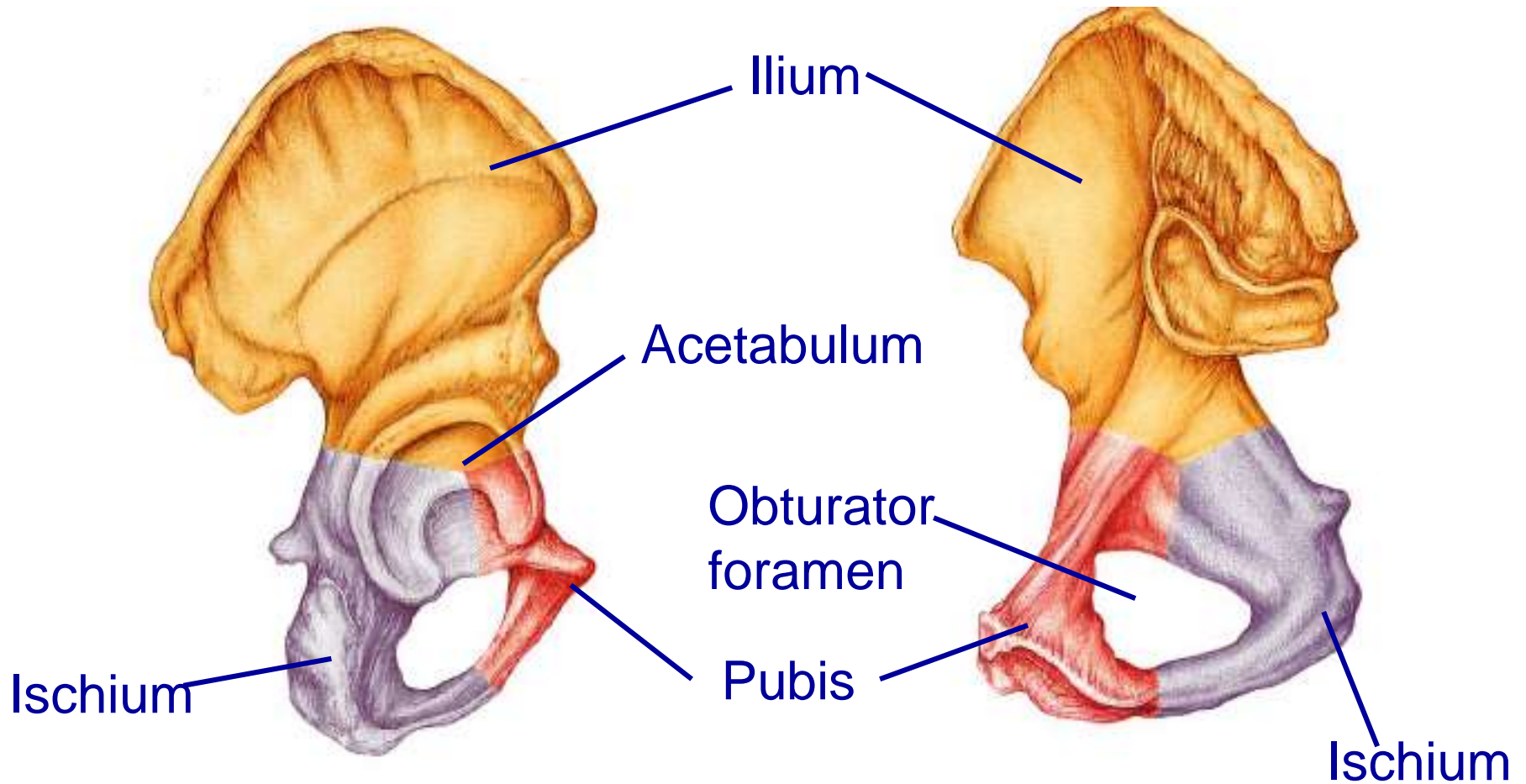

Male vs Female Pelvis



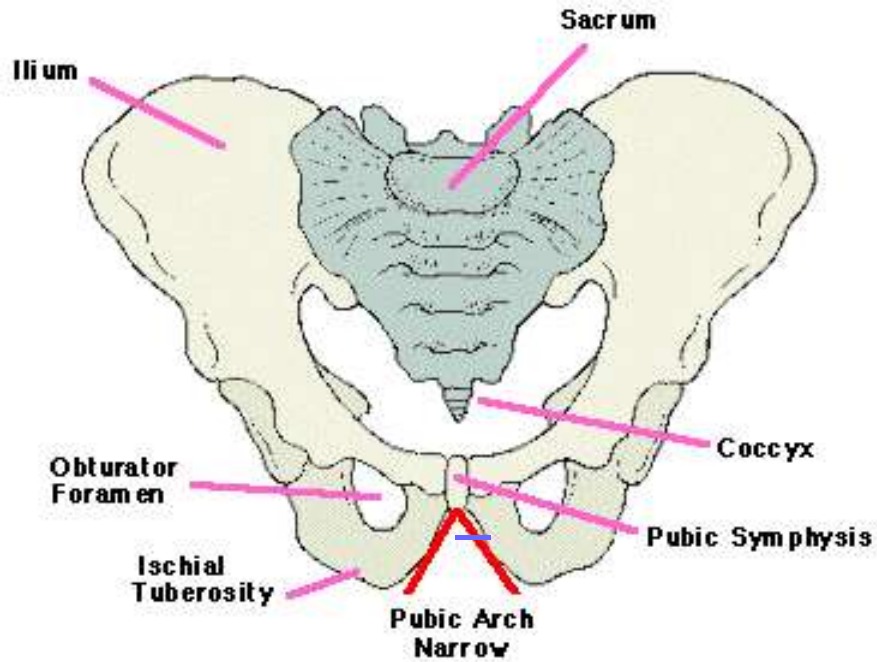

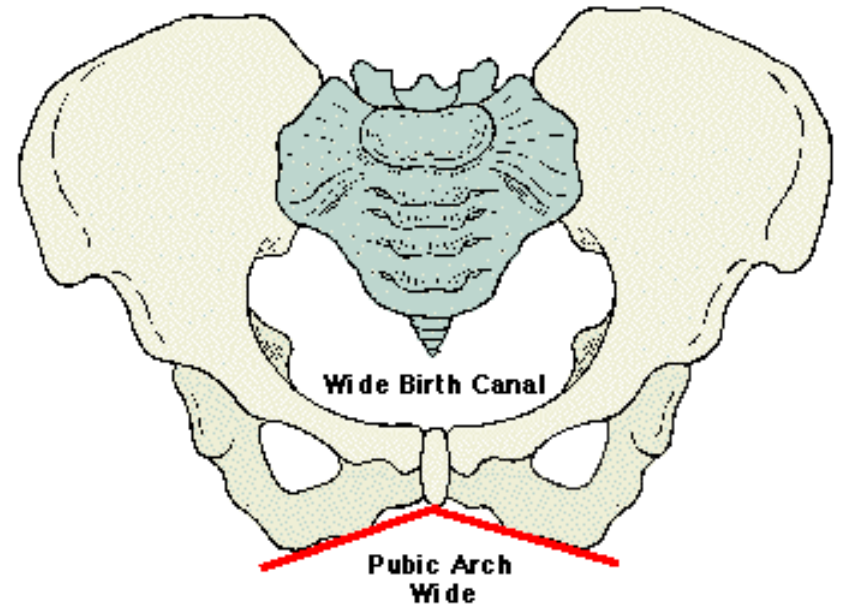

CHIMPANZEE

AUSTRALOPITHECUS
AFRICANUS

HUMAN



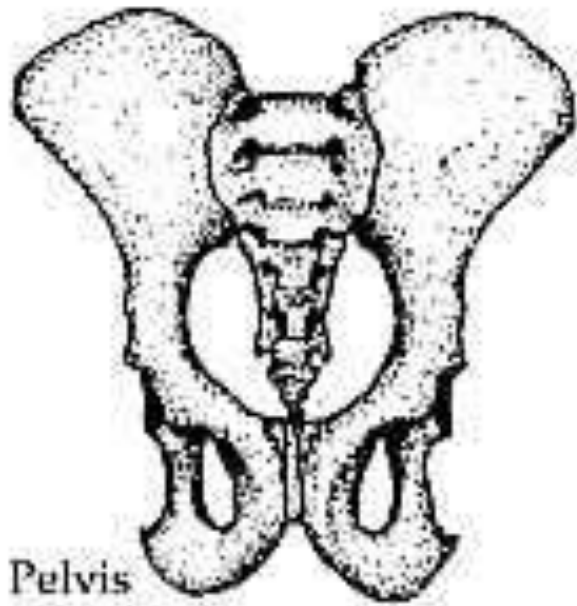

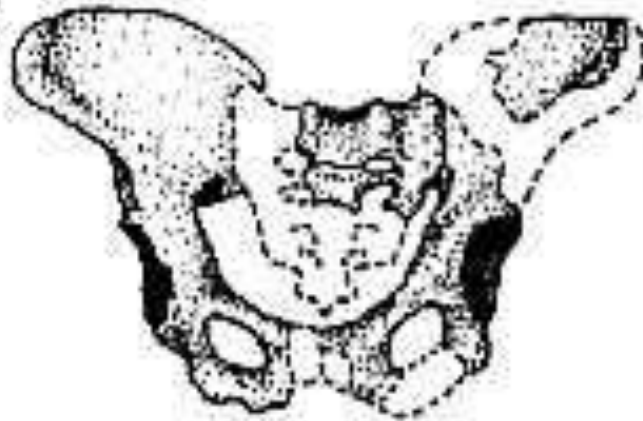

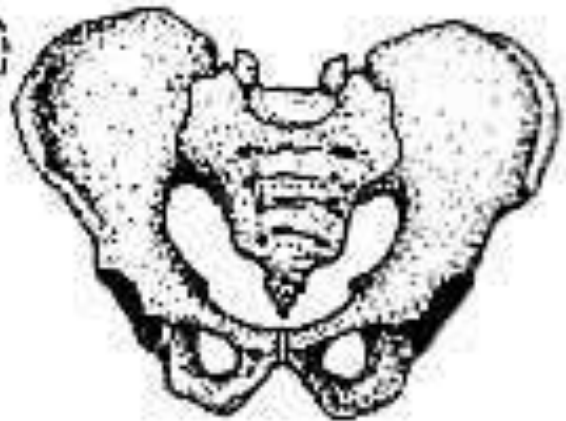

Pelvis



Femur



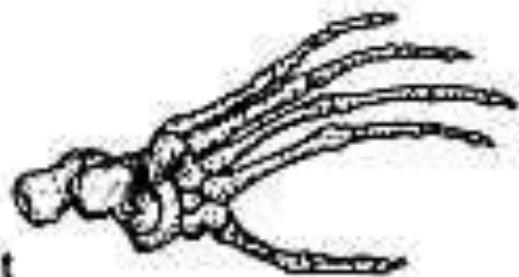

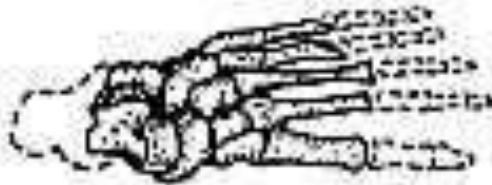

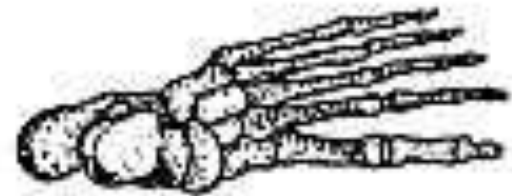

Foot

Appendicular Skeleton

The Lower Limb (Legs)



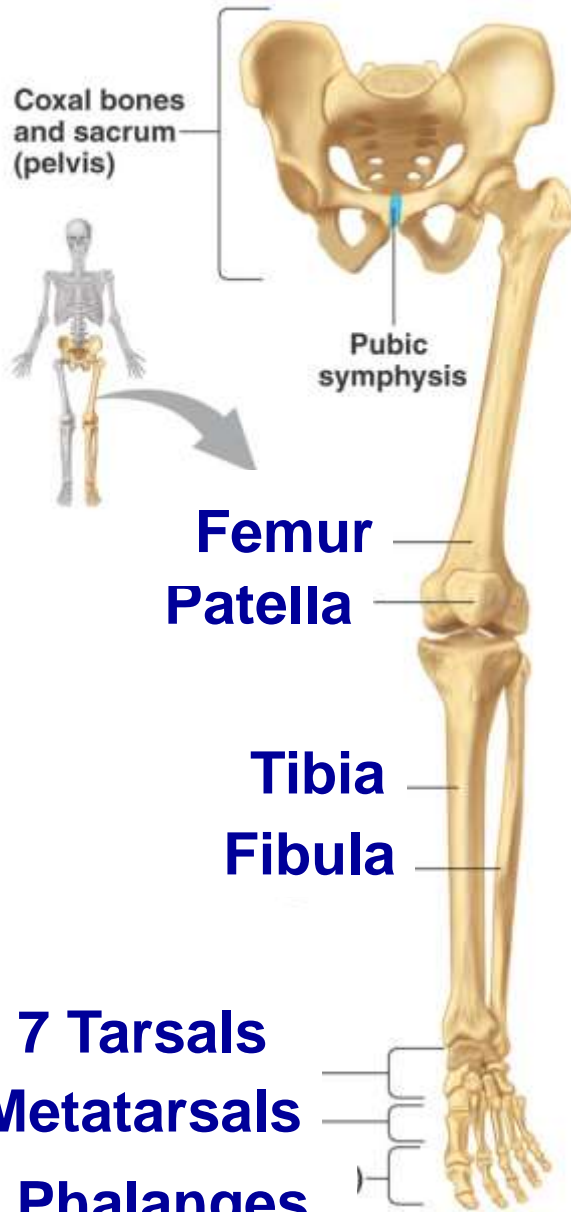

Femur

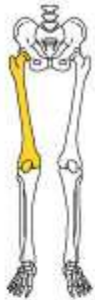

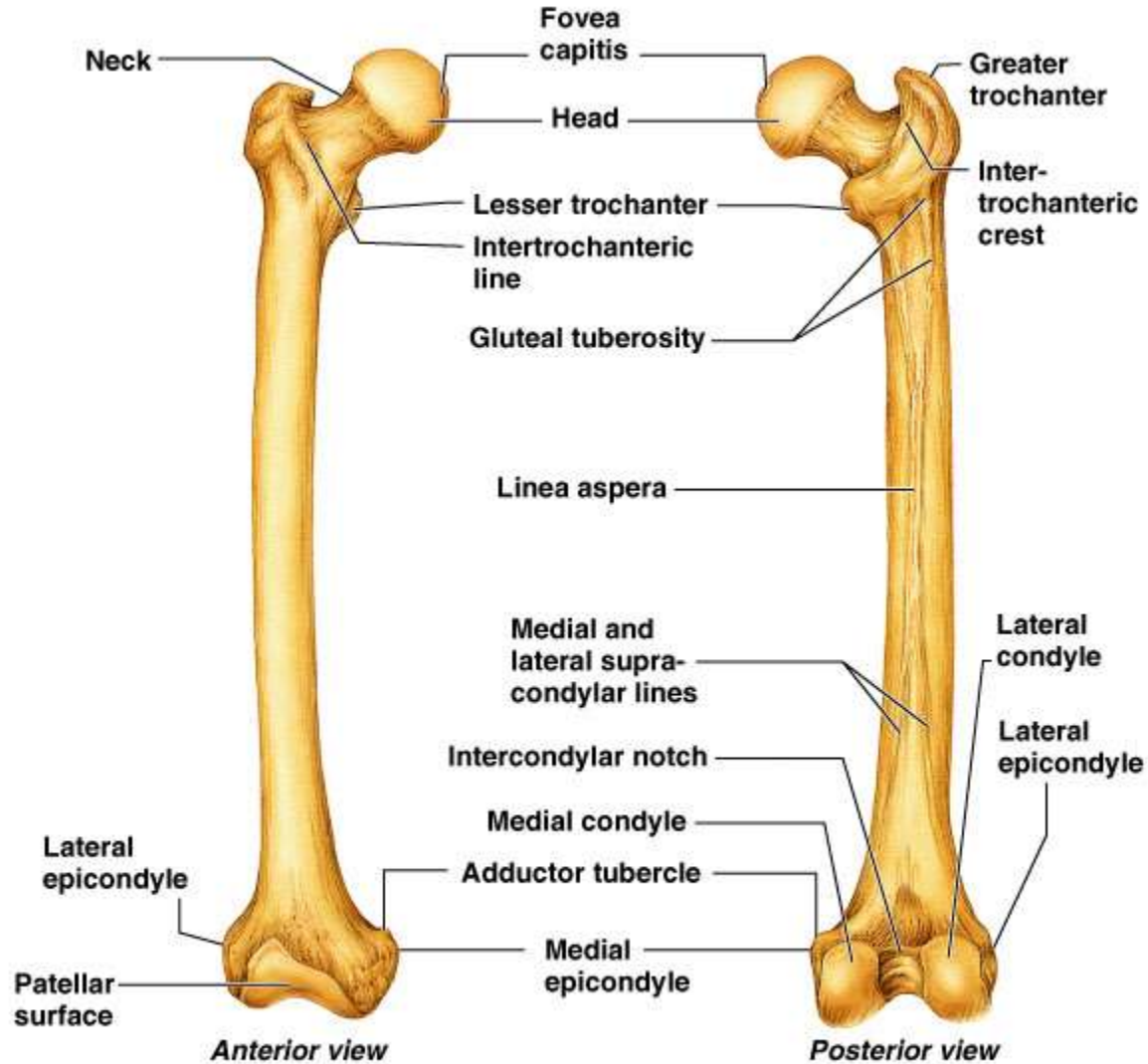

(b) Femur

Patella

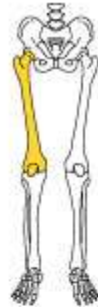

Apex
Anterior

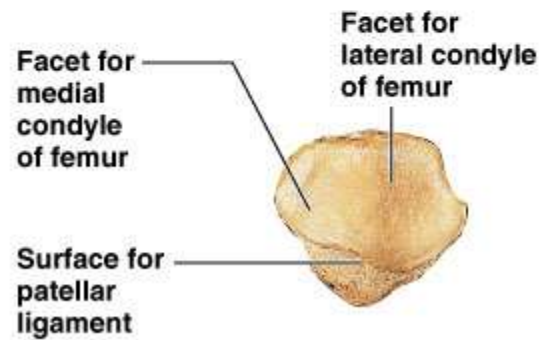

Posterior

Tibia & Fibula



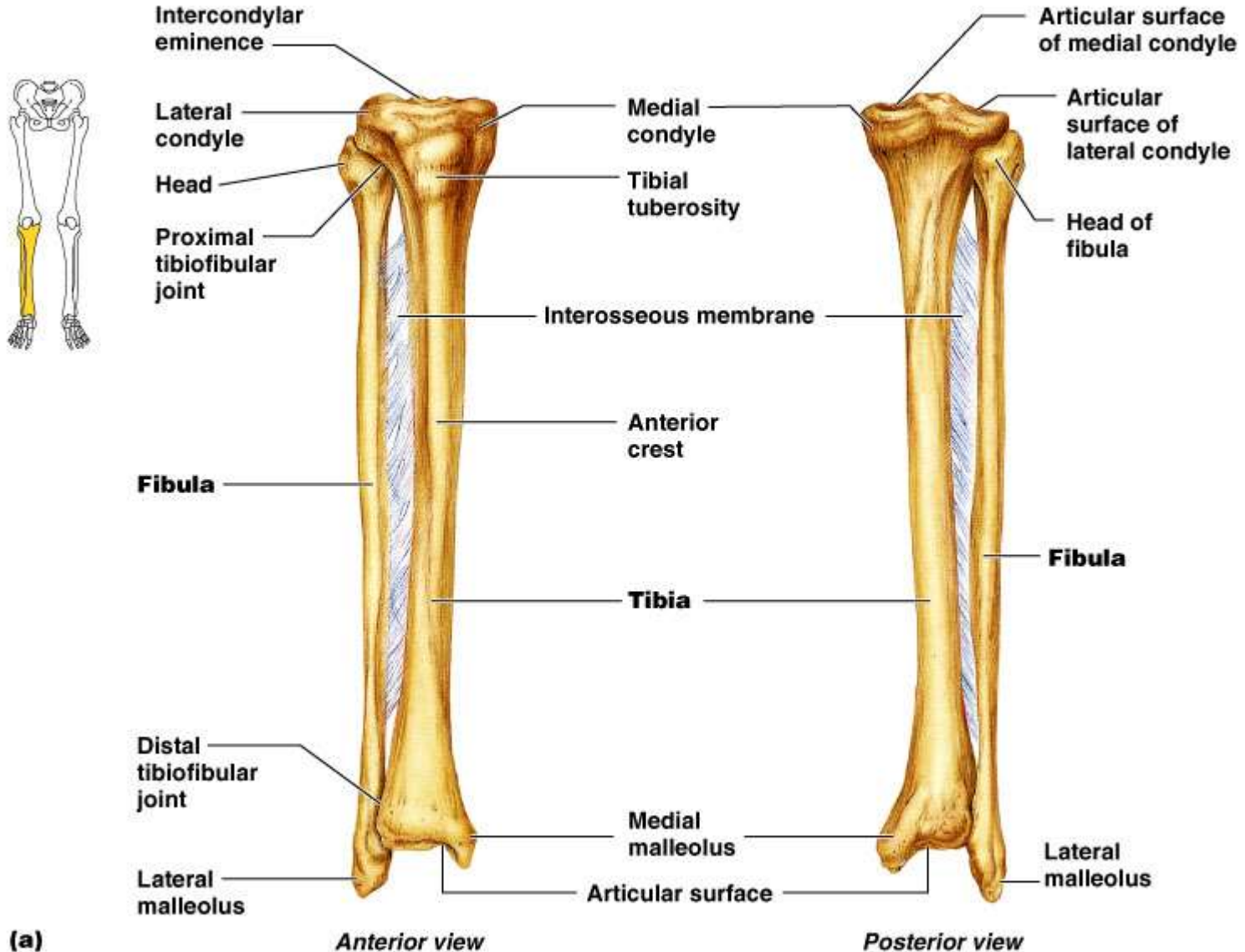

Foot



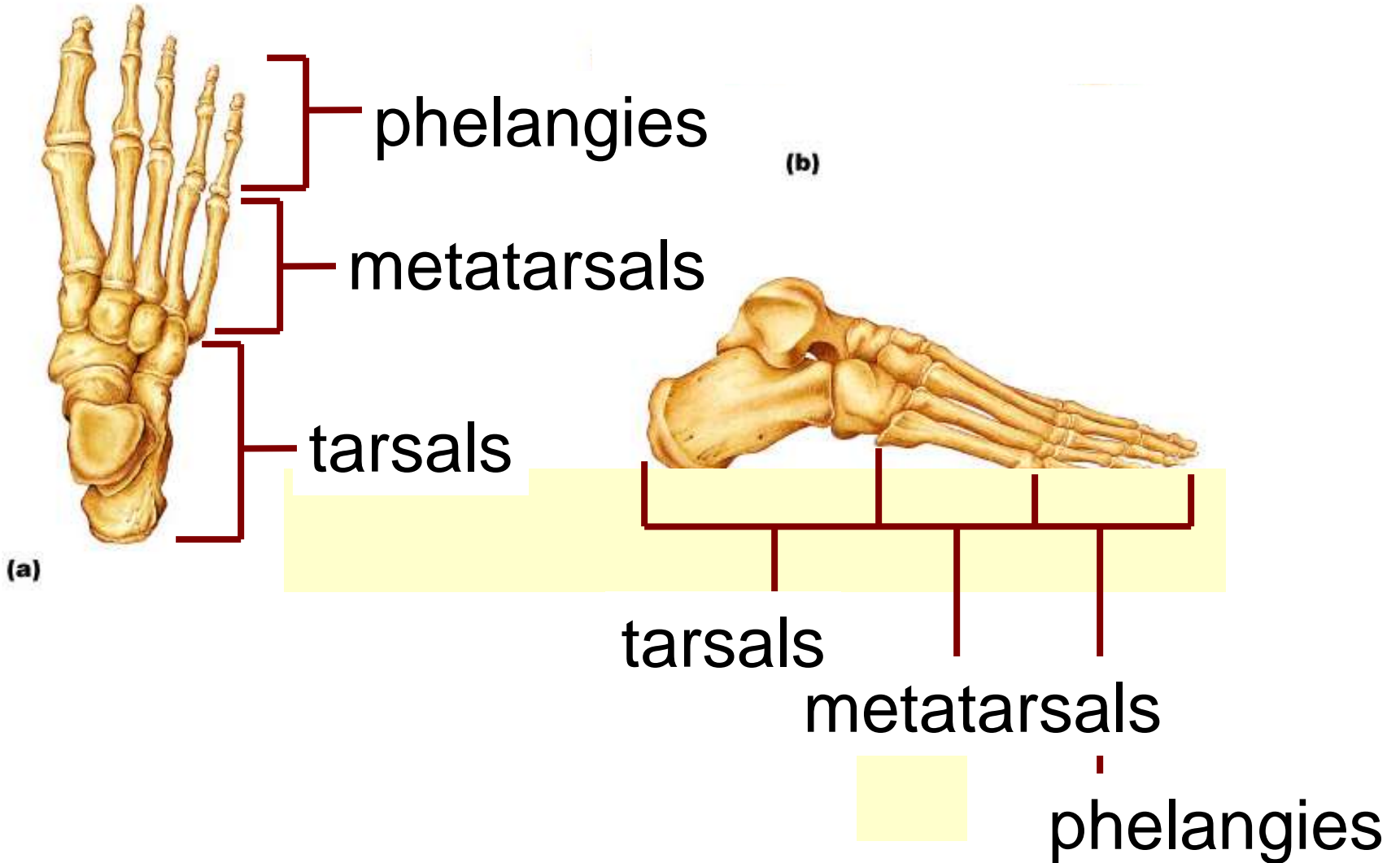

Fetal Skull



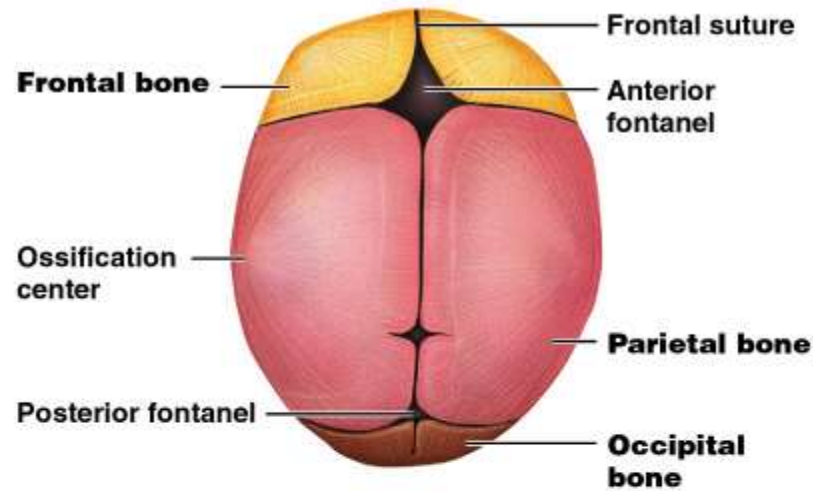

(a) Superior view



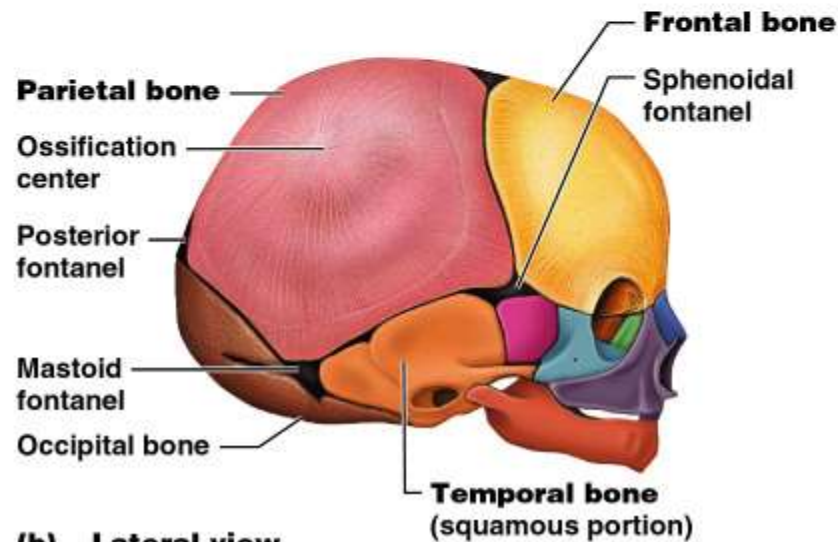

(b) Lateral view

Fibrous Joints

Immovable Joints (synarthrosis)



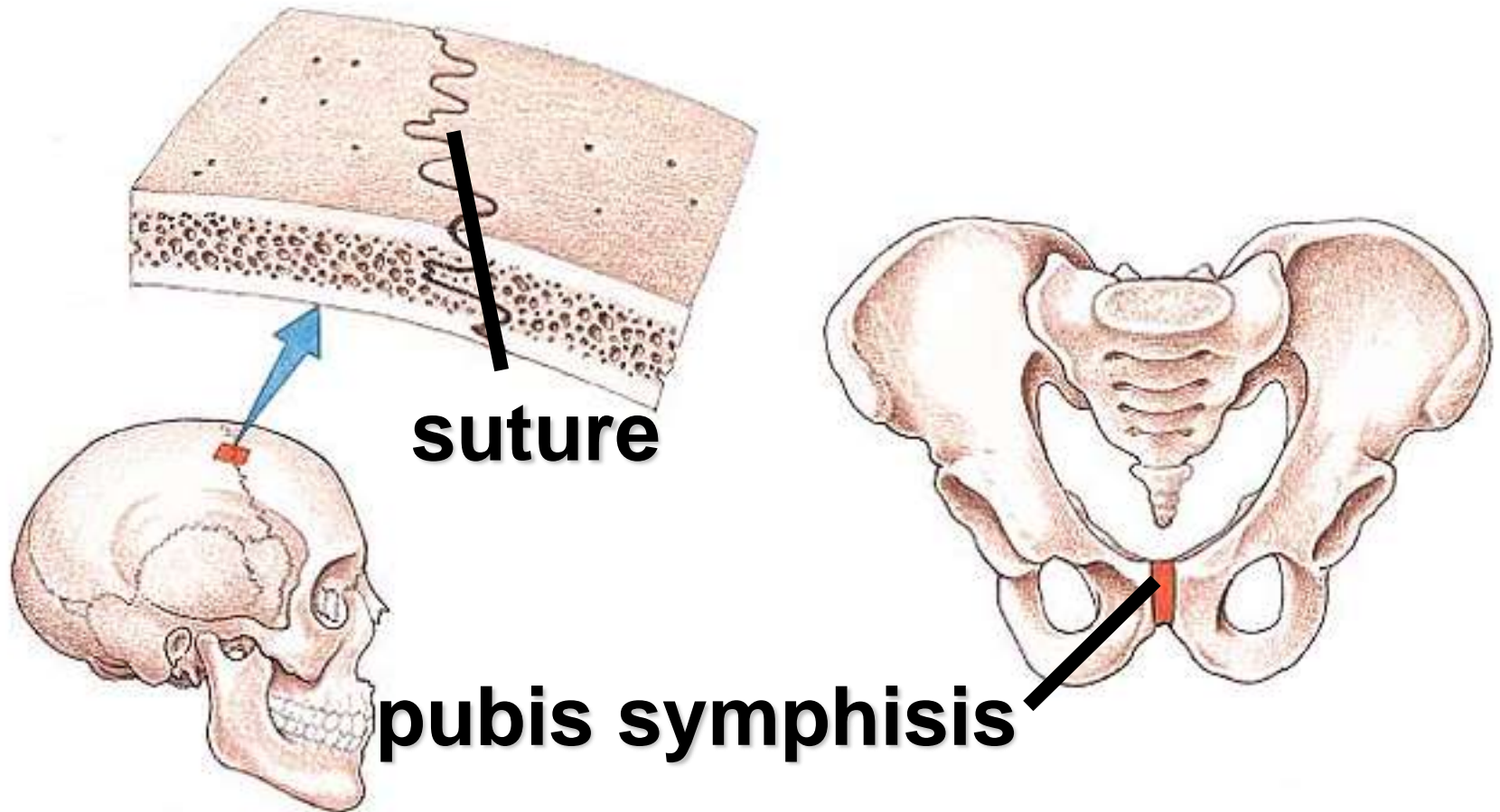

Cartilagenous Joints

Slightly Movable Joint

(amphiarthrosis)

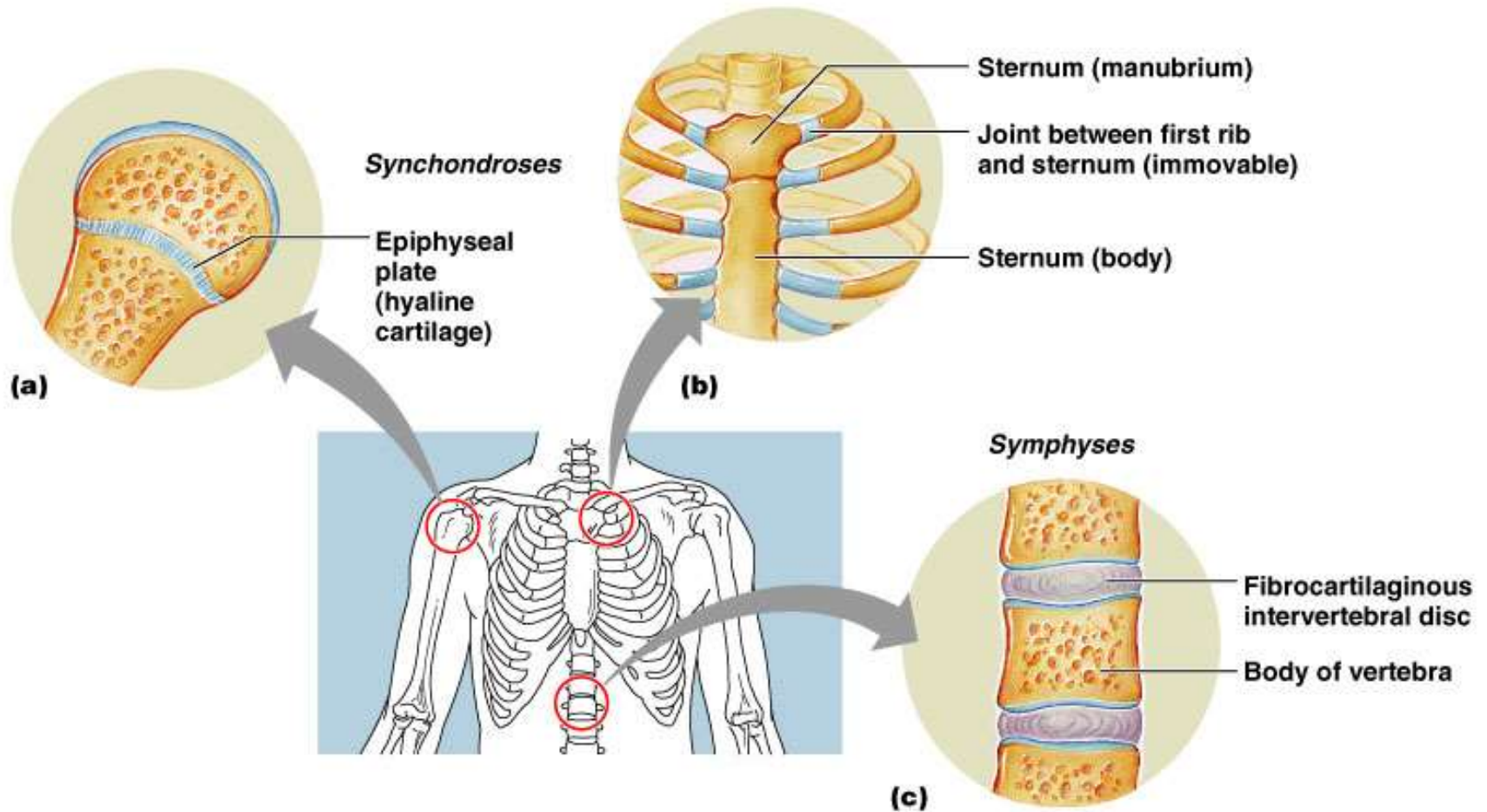

Synovial Joints

(diarthrosis)-



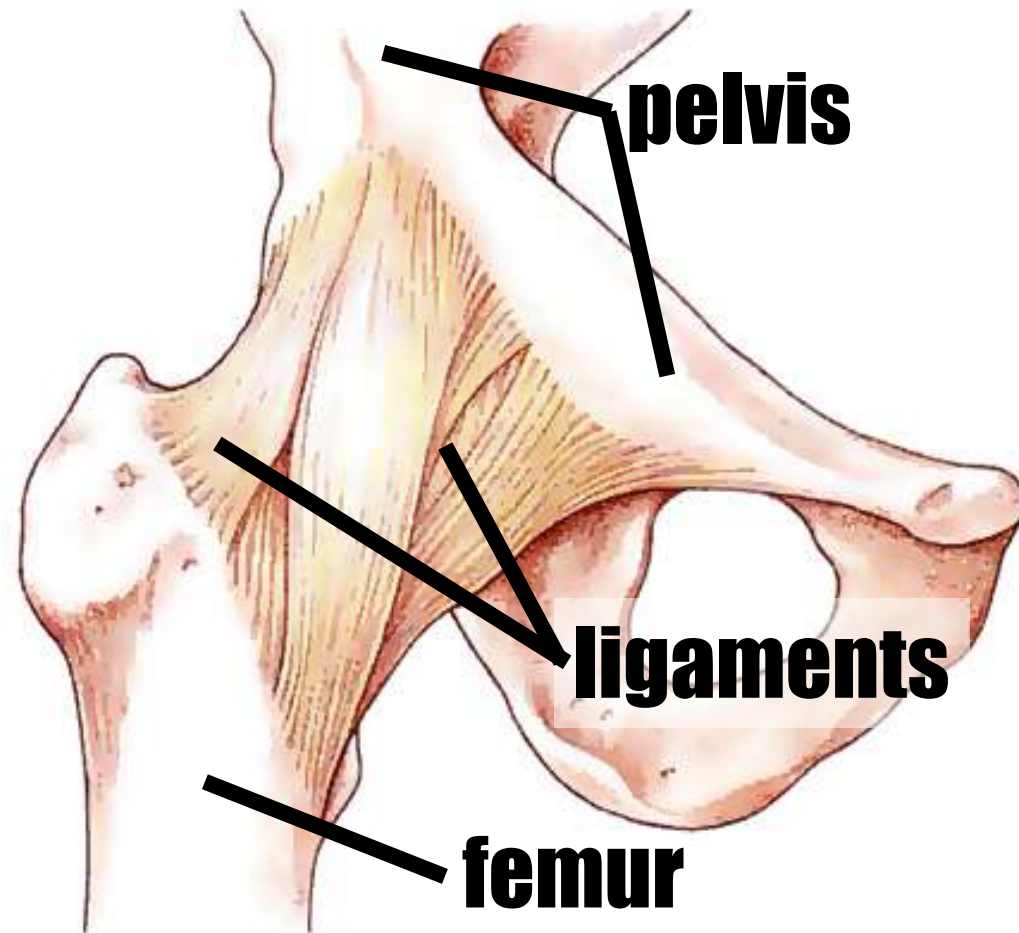

Synovial Joints

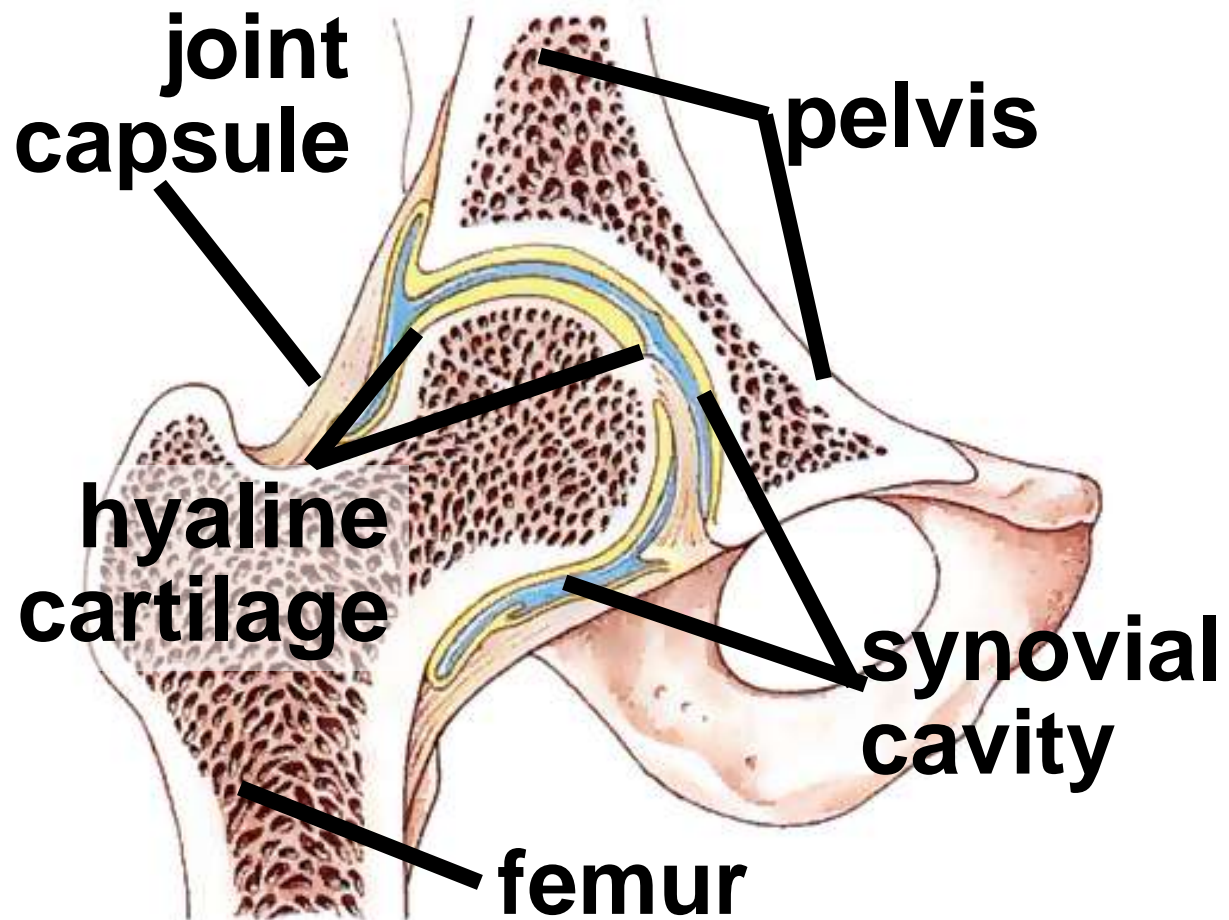

Knee Joint



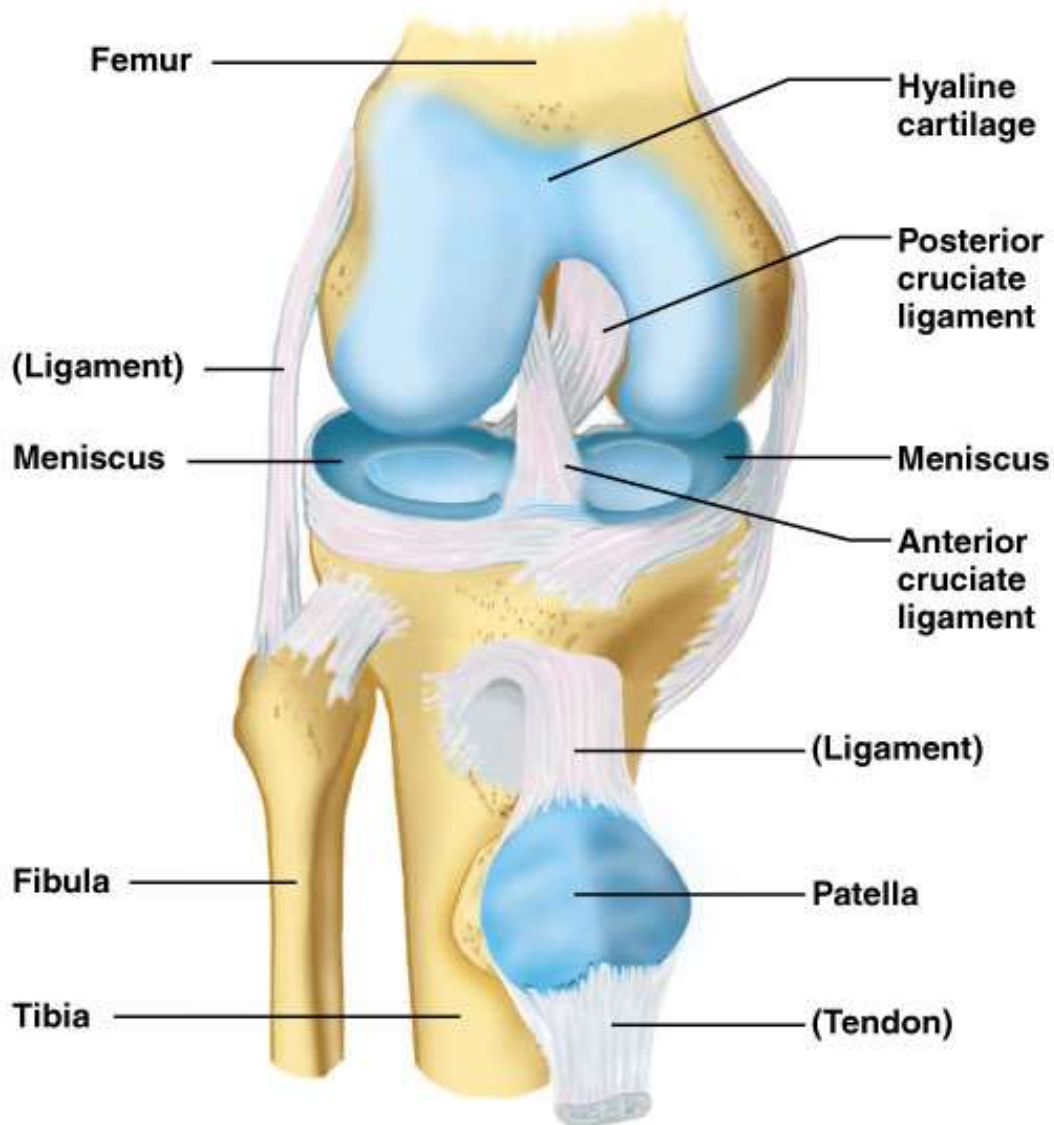

(a)

Synovial Joint Movement



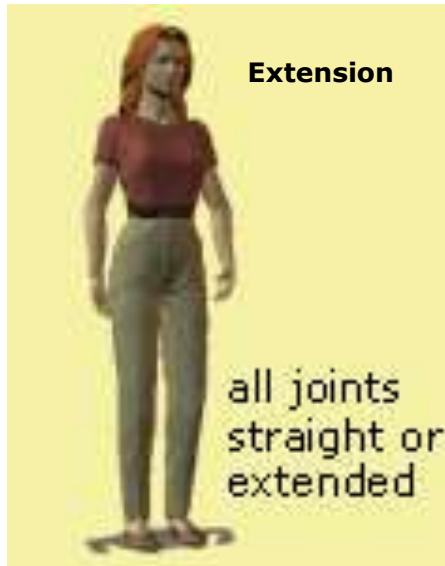

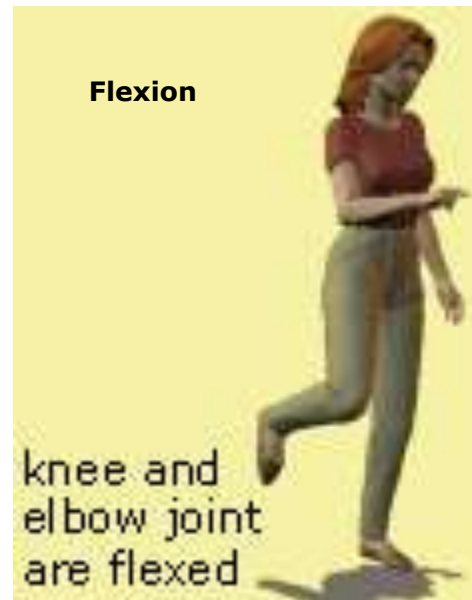

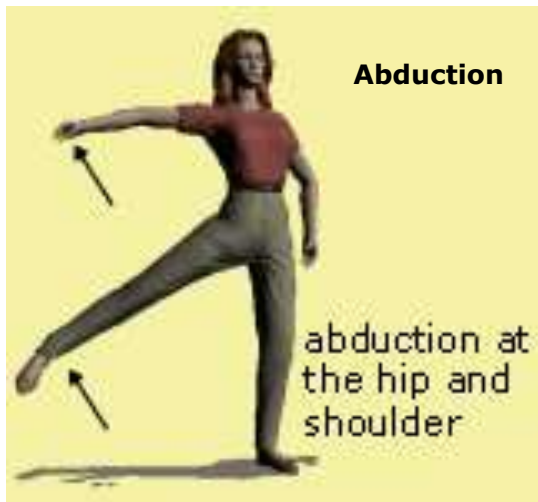

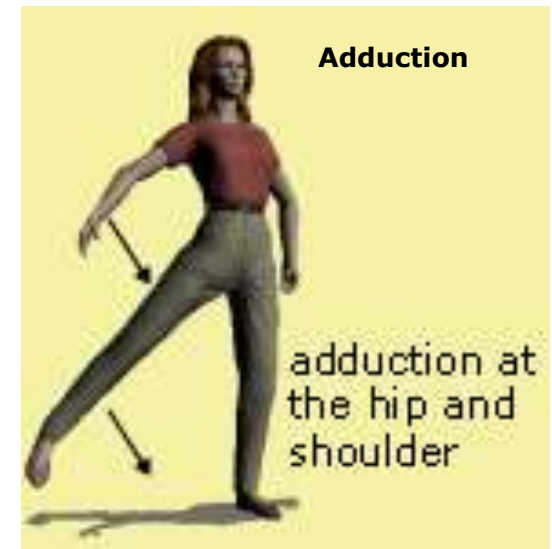

Fetal Skeleton

275 bones

12 weeks (6-9
inches long)



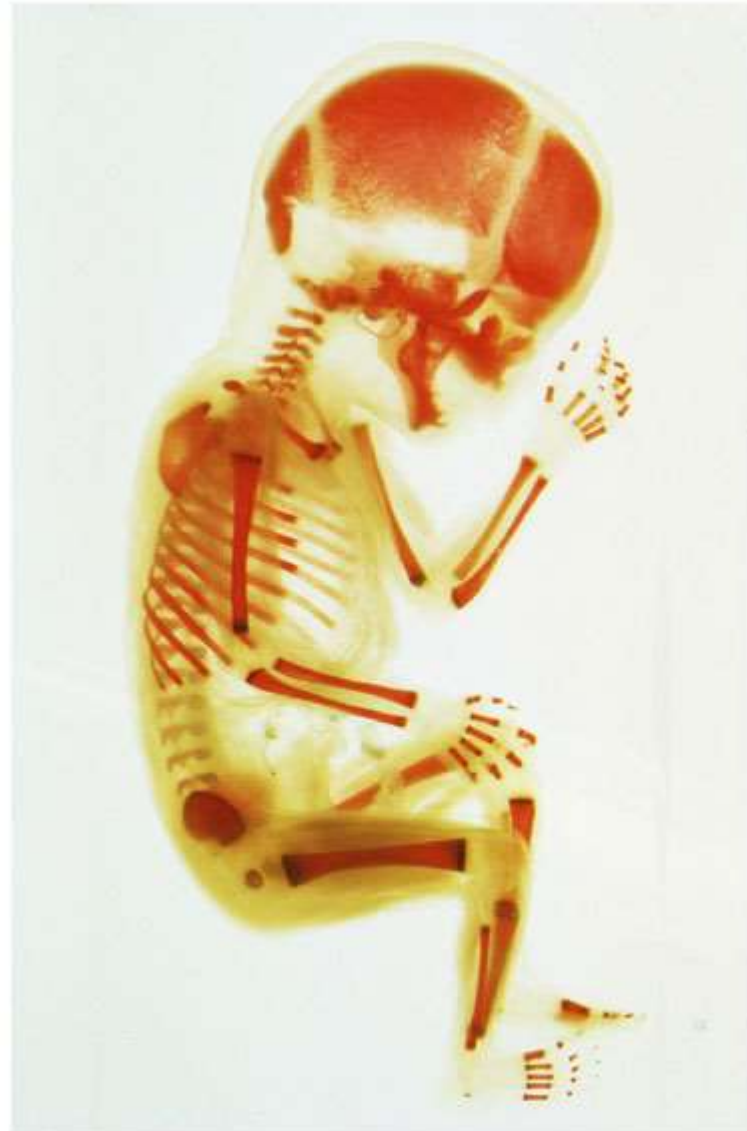

Fetus: 1st
2 months

Endochondral Ossification



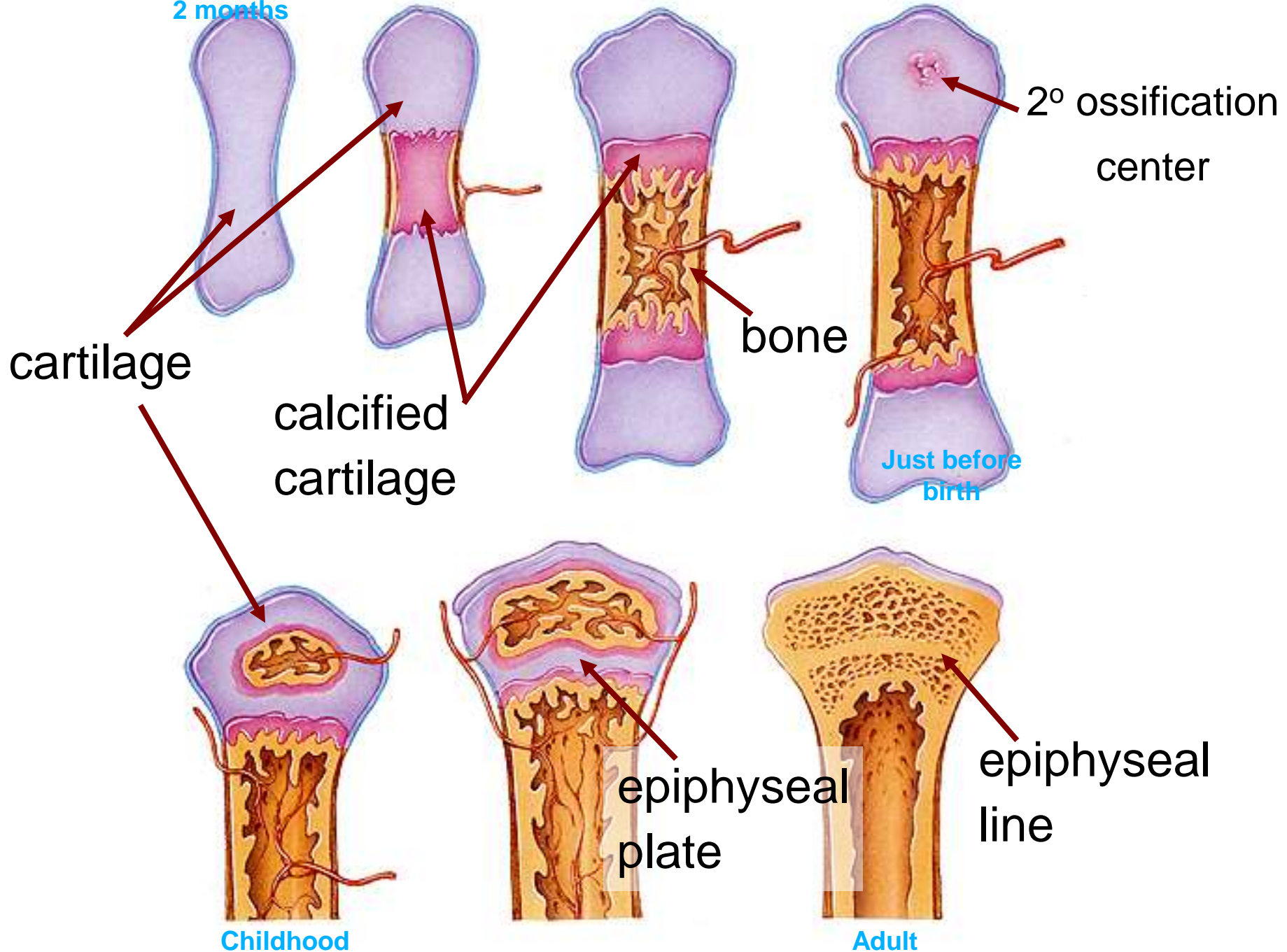

Bone cells that aid in remodeling

Osteoblast



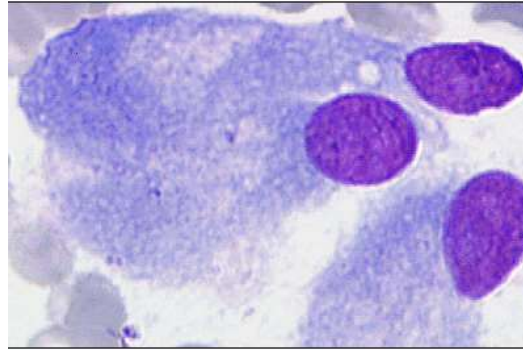

Builds new bone

Osteocyte



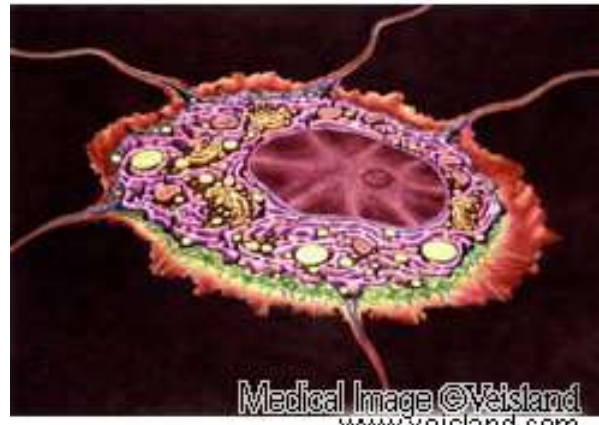

Mature bone cell

Osteoclast



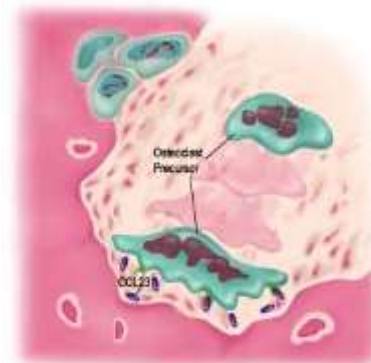

Eats bone

Bone Repair:

1. Electrical stimulation of the fracture site:

- Increases speed and completeness of healing
- The e- stimulation inhibits PTH and slow osteoclasts down from reabsorbing bone

2. Ultrasound treatment:

- Daily treatments reduce healing time of broken bones by 25-35%

3. Free vascular fibular graft technique:

- Transplant fibula in arm
- Gives good blood supply not available in other treatments

4. Bone substitutes:

- Crushed bone from cadaver- but risk of HIV and hepatitis
- Sea bone- coral
- Artificial bone- ceramic

R JH



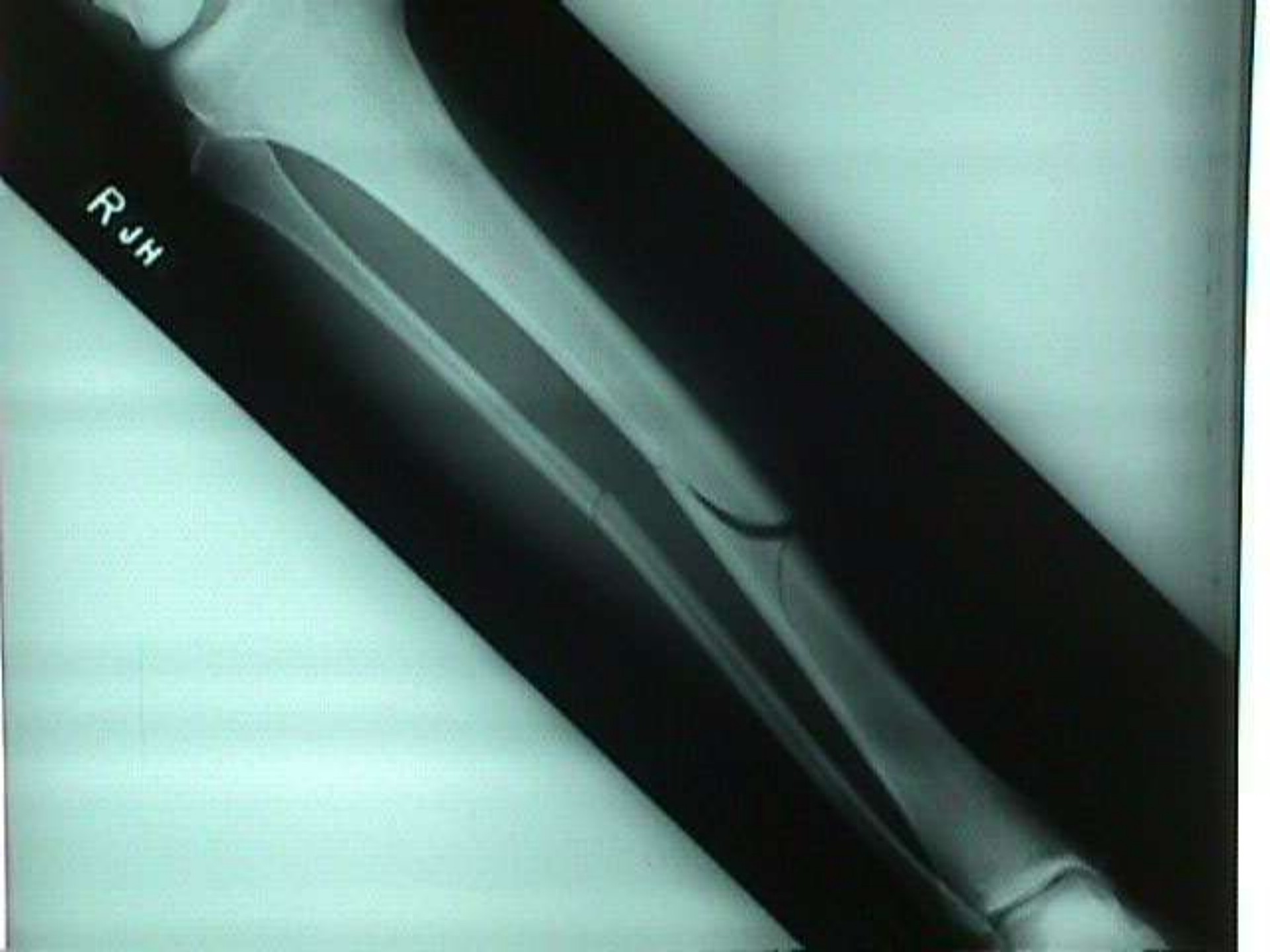

Repair of Fractures



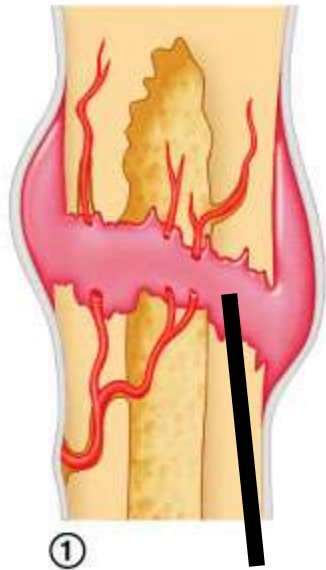

①

hematoma



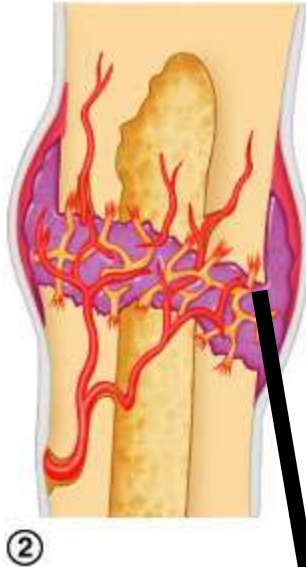

②

callus



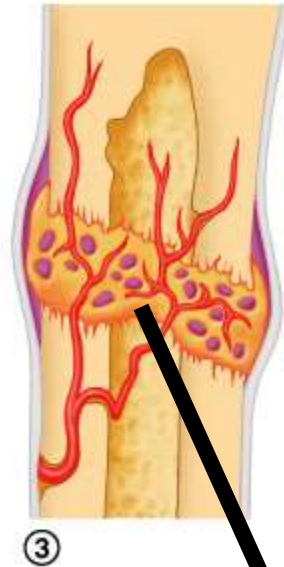

③

bony callus



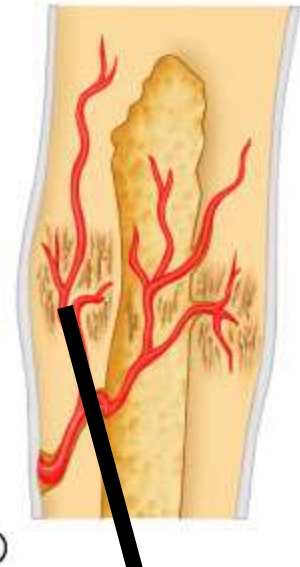

④

bone remodeling

Diseases of the Skeletal System:

Osteoporosis- bone reabsorption outpaces bone deposit; bones become lighter and fracture easier

Factors:

- age, gender (more in women)
- estrogen and testosterone decrease
- insufficient exercise (or too much)
- diet poor in Ca^{++} and protein
- abnormal vitamin D receptors
- smoking

Osteoporosis



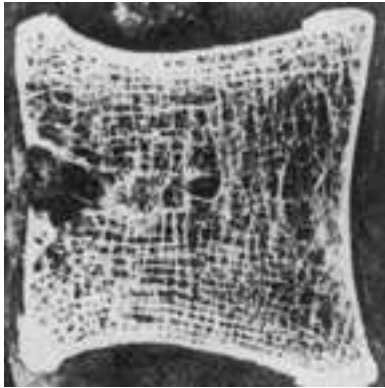

29



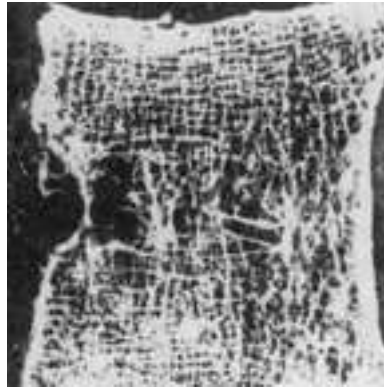

40



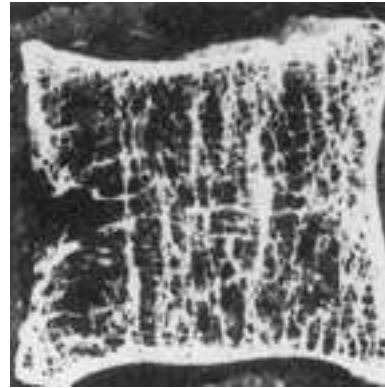

84



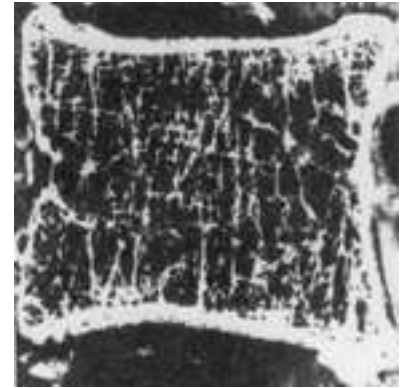

92

Diseases of the Skeletal System:

Rickets- vitamin D deficiency

Osteomalacia- soft bones, inadequate mineralization in bones, lack of vitamin D

Pagets Disease- spotty weakening in the bones, excessive and abnormal bone remodeling

Rheumatoid arthritis- autoimmune reaction







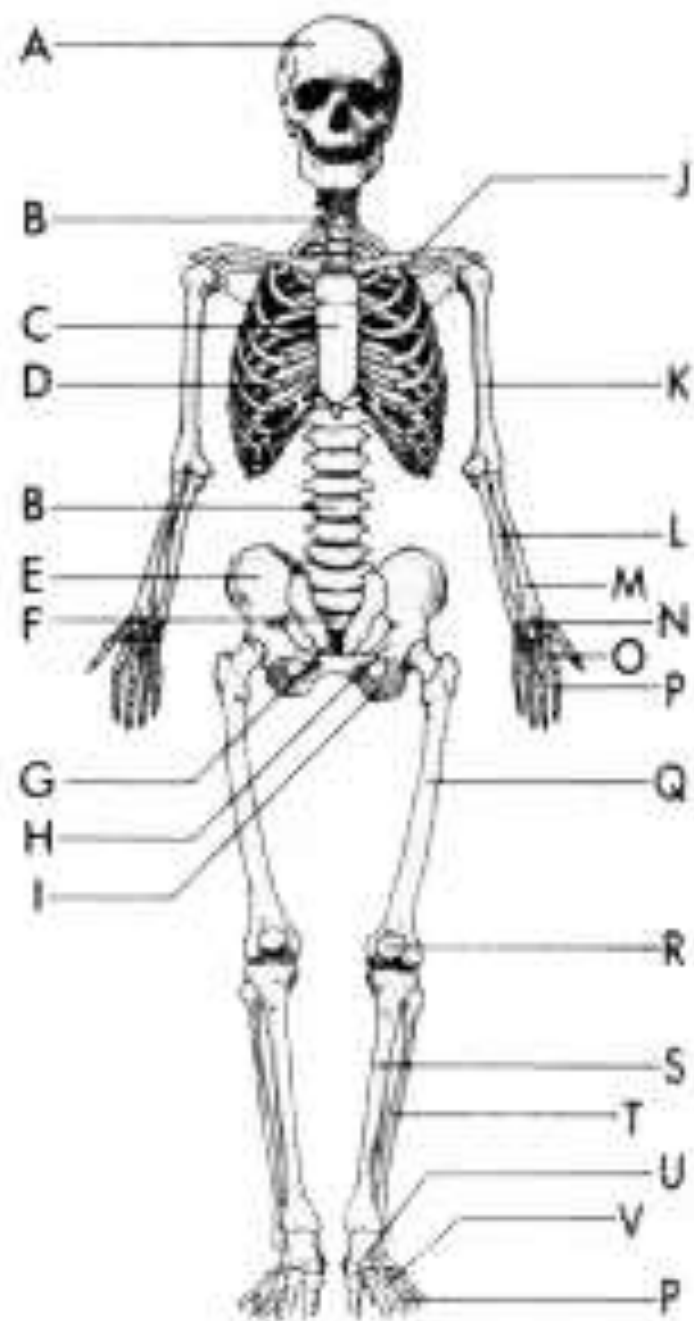

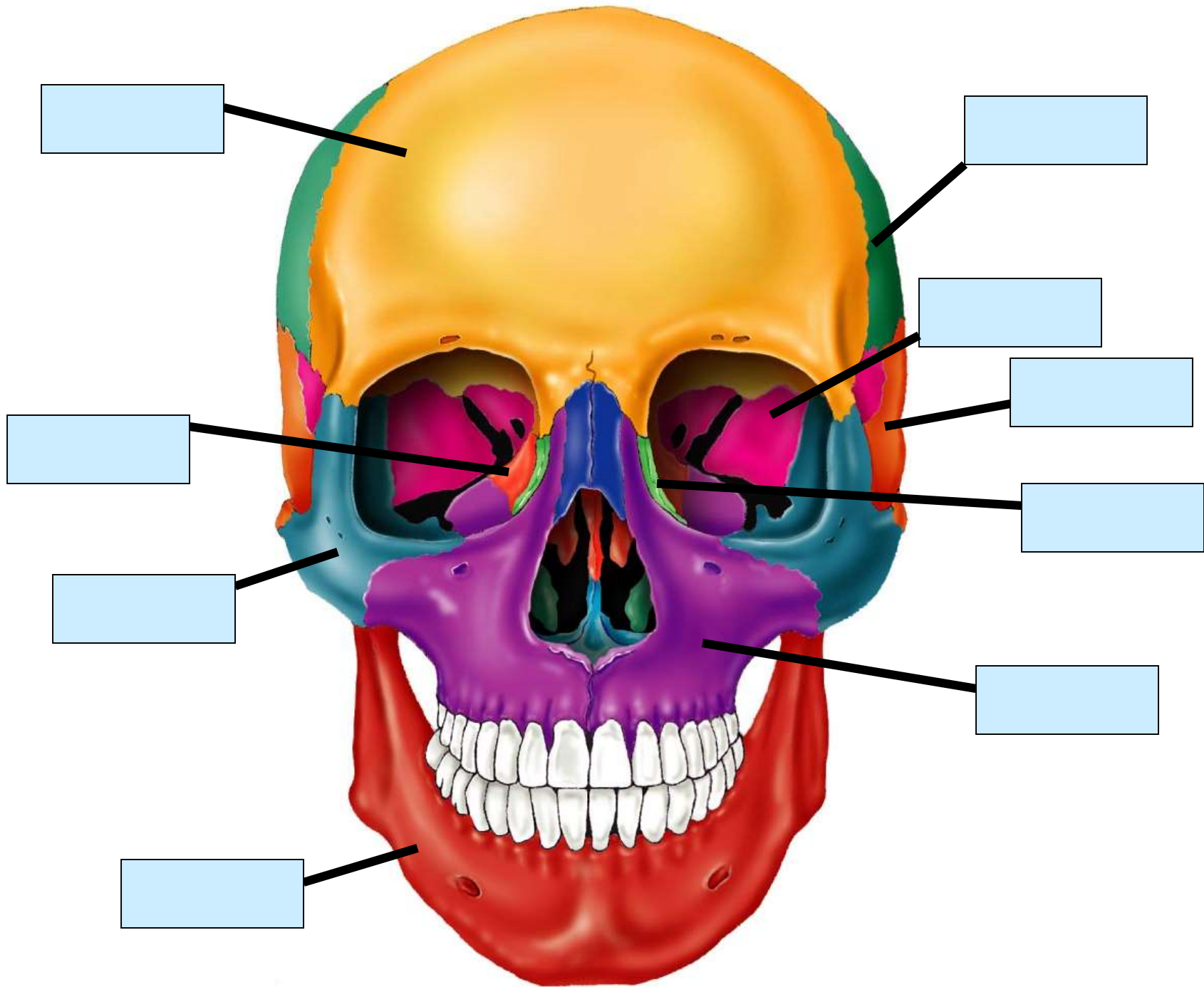

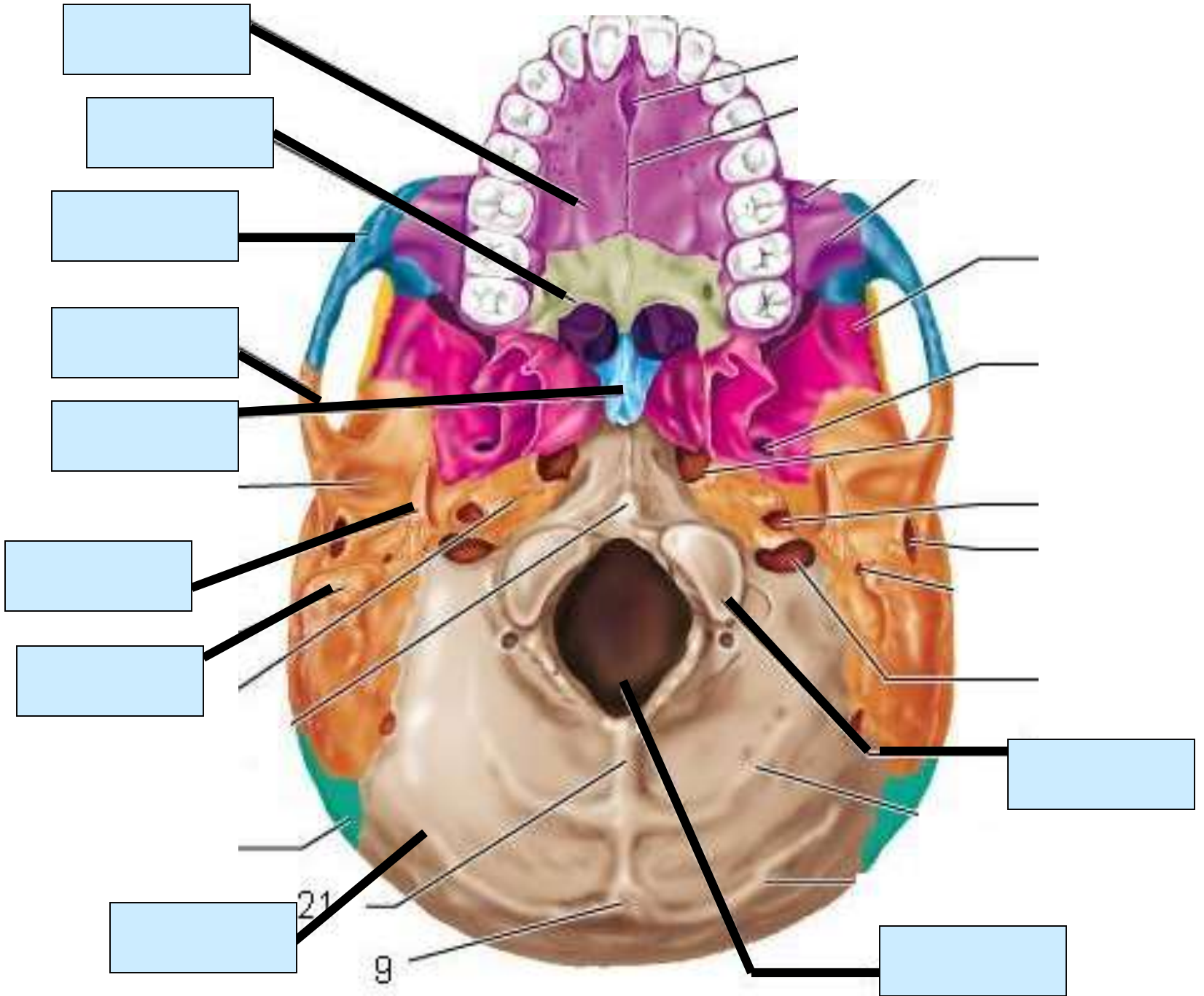

INQUIRY



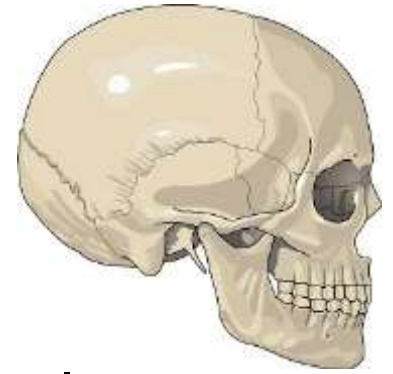

1. What is a fontanel?
2. How many bones in the adult skeleton?
3. What is the difference between the appendicular and axial skeleton?
4. What is a meniscus?
5. Demonstrate adduction.
6. Weight bearing vertebrae are called?
7. What does an osteoclast do?

Extra Credit: 1-page reaction paper on bipedalism and problems associated with our human frame. Attach article. Turn in 1-week from today.

<http://www.youtube.com/watch?v=DSHoonPWwXQ>